



Schlumberger

TRUCK OMAN

CONFIDENTIAL MEDICAL
TO BE COMPLETED BY THE EMPLOYEE

Med-check History Form		Name:	MANJEET SINGH	
		ID # (GIN)	138164317	
Place of examination MUSCAT		Date 05-10-2025	Mobile # 79607941 DATE OF BIRTH # 14/02/1994 IOB # HDD	
Age: 31/ M	Nationality: INDIAN	Blood Group	B+	
☒ Male ☐ Female	☒ Married ☐ Single ☐ Separated / Divorced	Number of children: 2		
DO YOU HAVE OR HAVE YOU HAD:- (Tick "Yes" or "No" column or put a (?) if uncertain exclude minor ailments.)				
	Y	N		Y
1. Stomach trouble		✓	21. Cancer	✓
2. Neck swelling/glands		✓	22. Heart Disease	✓
3. Difficulty in vision		✓	23. Rheumatic fever	✓
4. Any ear discharge		✓	24. Abnormal heartbeat	✓
5. Asthma/bronchitis		✓	25. High blood pressure	✓
6. Hayfever/other significant Allergy		✓	26. Stroke	✓
7. Any skin trouble		✓	27. Serious chest pain	✓
8. Tuberculosis		✓	28. Any blood disease	✓
9. Shortness of breath		✓	29. Kidney disease	✓
10. Coughed/vomited blood		✓	30. Blood in urine	✓
11. Severe abdominal pain		✓	31. Diabetes	✓
12. Stomach ulcer		✓	32. Headaches/migraine	✓
13. Recurrent indigestion		✓	33. Dizziness/fainting	✓
14. Jaundice or hepatitis		✓	34. Epilepsy	✓
15. Get Bladder disease		✓	35. Joints/spinal trouble	✓
16. Marked change in bowel habits		✓	36. Surgical operation	✓
17. Blood in stools (motions)		✓	37. Serious accident/fracture	✓
18. Marked change in weight		✓	38. Tropical disease	✓
19. Varicose veins		✓	39. Fear of heights	✓
20. Lump in breast/armpit				
How much tobacco each day?		Average daily alcohol consumption		
Have you ever taken illicit drugs? (X)				
FAMILY HISTORY: Diabetes (X) Tuberculosis (X) Epilepsy (X) Asthma (X) Eczema (X) Heart disease (X) High blood pressure (X) Stroke (X) Blood Disease (X) Cancer (X)				
PLEASE READ THE FOLLOWING STATEMENT AND IF YOU AGREE KINDLY SIGN IT:- I declared these statements to be true to the best of my knowledge and belief and I agree that the result of this medical examination in general terms may be revealed to the Company's Doctors, and the details sent to them by the examining Doctor.				
Date 05-10-2025				
Signature of Applicant:				





Schlumberger **CONFIDENTIAL MEDICAL**

TO BE COMPLETED BY THE EXAMINING PHYSICIAN

PHYSICAL EXAMINATION IF ABNORMAL, PLEASE DETAIL
MANJEET SINGH

Visual Fields:	NORMA Normal		Color Vision:	NORMA Normal	
Speech:			Whisper test:		
Near Vision Right eye:			Near Vision Left eye:		
Distant Vision Left eye:	6/6		Distant Vision Right eye:	6/6	
Height: 177 CM	Weight: 84 KG	BMI: 26.81	BP: 135/85 MMHG	Pulse: 63 B/MIN	
Body System/Organ	N	A	Abnormality if any		
Eyes and pupils	✓				
Ear/nose/throat	✓				
Teeth and mouth	✓				
Lungs and chest	✓				
Cardiovascular	✓				
Abdomen	✓				
Hemial orifices	✓				
Anus and rectum					
Genito-urinary					
Extremities	✓				
Musculoskeletal	✓				
Skin/varicose veins	✓				
Neurological	✓				
Mental fitness	✓				
Breast					



Signature

Schlumberger CONFIDENTIAL MEDICAL

TO BE COMPLETED BY THE EXAMINING PHYSICIAN

Name:	Age:	Sex:	Company:	ID (GIN)
MANJEET SINGH	31	Male	TO	138164317

Blood Group
B +ve

Allergies:			
Vaccination	Date of Initial Injection	Booster Due Date	
Hepatitis A:			
Hepatitis B:			
Typhoid Fever			
Influenza			

Tests Results	
Audiogram:	1. ☒ NORMAL 2. ABNORMAL
DSU 5 Panel	

ECG:	1. ☒ NORMAL 2. ABNORMAL
Chest X-Ray	NO Abnormalities

Blood Investigations:					
RBCs	5.5	X10 ¹² /UL	SGOT	71.9	/UL
WBCs	9.3	X10 ⁹ /UL	SGPT	128.3	/UL
NEUTRO	55	%	GGT	29	/UL
EOSINO	01	%	FBS	186	MG/DL
BASO	00	%	CHOLESTEROL	271	MG/DL
LYMPHO	41	%	HDL	46.2	MG/DL
MONO	03	%	LDL	-	MG/DL
HEMATOCRIT	47.7	FL	TRIGLYCERIDES	635.4	MG/DL
HEMOGLOBIN	15.6	G/DL	CREATININE	1.80	MG/DL
ESR	06	mm/hr	URIC ACID	6.7	MG/DL

Urine Analysis			
Blood	PRESENT / ☒ ABSENT	Sugar	GLUCOSE - ☒ N/A
Albumin	PRESENT / ☒ ABSENT	Others	PROTEIN - 1-3 CELLS/HP

Stool Analysis			
Parasites	OVA/CYST - PRESENT / ☒ ABSENT	Blood:	RBC'S - 0- CELLS/HP

Comments	High Lipid + elevated liver enzymes Referred - FTM attached.
----------	---

Examining Physician:

(Signature)



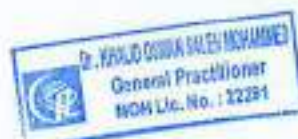

Schlumberger-Private

Medical Fitness Certificate

Name of the Examined employee: **MANJEET SINGH**

Age: **31/M**

GIN: **138164317**

Job Title: **HDD**

Date of Medical Examination: **05/10/2025**

Examining Physician: **DR. HASHIM ABDALLAH**

Medical Centre: **PEACELAND MEDICAL CENTER**

Company: **TRUCK OMAN**

Assessment Result:

FIT

Fit to work without restrictions



This Certificate is valid for 3 years from the date of medical examination

Fitness Classifications:

- ☒ Fit to work without restrictions
- ☐ Fit to work with restriction
- ☐ Unfit to work Temporarily or Definitely

Restrictions List:

- R1: Unfit to work offshore, on marine vessels and in remote locations.
- R2: Unfit for Lifting and strenuous efforts.
- R3: Unfit to work in certain countries, check with Geomarket health advisor.
- R4: Unfit to work in jobs requiring precise color vision.
- R5: Unfit to work in job with high level of noise.
- R6: Unfit to work in high risk of malaria countries
- R7: Unfit to work in extreme heat.
- R8: Unfit to work in extreme cold.
- R9: Contact Geomarket health advisor/international medical coordinator – there exist specific restriction.
- R10: Unfit to work for a temporarily of time until further notice.
- R11: Unfit to work in jobs requiring good visual acuity (Ex: driving company vehicle).
- R12: Fit only for defined Period (1, 3 or 6 months) and must be reassessed and fitness redefined.
- R13: Unfit to drive company vehicle.
- R14: Unfit to fly long haul flights.
- R15: Unfit to work in heights and confined spaces.





Patient ID	: 59262	Doc No	: 65633
Name	: MANJEET SINGH	Doc Date	: 06/10/2025 11:56
Age, Gender	: 31Y, Male	Bill No	: 81855
Nationality	: INDIAN	Bill Date	: 05/10/2025 08:39
GSM No	: 79607941	Approved Date	:
Doctor's Name	: DR.HASHIM ABDALLAH	Collected Time	: 05/10/2025 08:55
Customer	: TRUCK OMAN EQUIPMENT RENTEL LLC	Recieved Time	: 05/10/2025 08:55

Remarks:

Reported By:
Lab Tech

Verified By:
Lab Tech

Approved By:
Lab Tech

Sr Lab Technologist

St. Lab Technologist

Printed at: 28/10/2025 11:56:05

plinc31:8644 Homovitislav Lab Result Entry

DEPARTMENT OF LABORATORY

Patient ID	: 59262	Doc No	: 65633
Name	: MANJEET SINGH	Doc Date	: 06/10/2025 11:56
Age, Gender	: 31Y, Male	Bill No	: 81855
Nationality	: INDIAN	Bill Date	: 05/10/2025 08:39
GSM No	: 79607941	Approved Date	:
Doctor's Name	: DR.HASHIM ABDALLAH	Collected Time	: 05/10/2025 08:55
Customer	: TRUCK OMAN EQUIPMENT RENTEL LLC	Recieved Time	: 05/10/2025 08:55

Test	Result	Unit	Normal Range
VLDL	127	mg/dl	2.0 - 30 mg/dl
LIVER FUNCTION TEST- LT			
ALKALINE PHOSPHATASE	55	U/L	53 - 128 U/L
S. BILIRUBIN TOTAL	0.58	mg/dl	0 - 2.0 mg/dl
S.G.O.T.	71.9	U/L	0 - 35.0 U/L
S.G.P.T.	128.3	U/L	10 - 45 U/L
ALBUMIN.	4.37	g/dl	3.50 - 5.20 g/dl
TOTAL PROTEIN.	7.18	g/dl	6 - 8 g/dl
S. BILIRUBIN DIRECT	0.18	mg/dl	0.0 - 0.20 mg/dl
GGT.	29	U/L	5 - 50 U/L
RENAL FUNCTION TEST			
UREA	20.5	mg/dl	18.0 - 55.0 mg/dl
S.CREATININE	1.3		0.70 - 1.30 mg/dl
S.URIC ACID	6.7	mg/dl	3.5 - 7.2 mg/dl
URINE ROUTINE ANALYSIS			
PHYSICAL			
Quantity	5	ml	
Colour	Yellow		
Sp. Gravity	1.030		
pH	Acidic		
Appearance	Clear		
CHEMICAL			
Nitrite	Negative		
Protein	Negative		
Glucose	Negative		
Ketones	Negative		
Urobilinogen	Normal		
Bilirubin	Negative		
Blood	Negative		
MICROSCOPIC			
RBC CELLS	1-3		

Remarks:

Reported By:
Lab Tech

Verified By:
Lab Tech

Approved By:
Lab Tech

Sr Lab Technologist

Sr. Lab Technologist

Printed at: 25/10/2025 11:56:05



DEPARTMENT OF LABORATORY

Patient ID	: 59262	Doc No	: 65633
Name	: MANJEET SINGH	Doc Date	: 05/10/2025 11:56
Age, Gender	: 31Y, Male	BRI No	: 81855
Nationality	: INDIAN	BRI Date	: 05/10/2025 08:39
GSM No	: 79607941	Approved Date	:
Doctor's Name	: DR.HASHIM ABDALLAH	Collected Time	: 05/10/2025 08:55
Customer	: TRUCK OMAN EQUIPMENT RENTEL LLC	Received Time	: 05/10/2025 08:55

Test	Result	Unit	Normal Range
EPITHELIAL CELLS	0-1		
RBC	0-1		
CASTS	NIL		
CRYSTALS	NIL		
BACTERIA	NIL		
OTHERS	NIL		
STOOL ROUTINE ANALYSIS			
PHYSICAL			
Colour	Brownish		
Consistency	Soft		
Reaction	Alkaline		
Mucus	NIL		
MICROSCOPIC			
Ova:	NIL		
Cyst.	NIL		
Fus Cells:	1-2	Cells/hpf	
RBCs	0-1	Cells/hpf	
Others	NIL		
Bacteria	NIL		
DRUG TESTING			
AMPHETAMINES(AMP)	NEGATIVE		
MORPHINE(MOP)	NEGATIVE		
COCAINE(COC)	NEGATIVE		
PHENCYCLIDINE(PCP)	NEGATIVE		
METHAMPHETAMINE(MET)	NEGATIVE		
TRAMADOL(TRA)	NEGATIVE		
BARBITURATES(BAR)	NEGATIVE		
BENZODIAZEPINES(BZO)	NEGATIVE		
MEDTHODONE(MED)	NEGATIVE		
TRICYCLIC ANTIDEPRESSANTS	NEGATIVE		
MARIJUANA(THC)	NEGATIVE		

Remarks:

Reported By:
Lab Tech

Verified By:
Lab Tech

Approved By:
Lab Tech

Sr. Lab Technologist



Sr. Lab Technologist

Printed on: 05/10/2025 11:56:05



ID

Heart Rate: 63bpm

prescribed by:

Na

MANIT SMCH
PID: 99262 Age: 31y Male No: 0053

R Int.: 134 ms
RS Dur.: 112 ms
T/QTc: 402/410 ms
P-R-T axes:



Specif. IUCB87 31JUN 05-10/23 08:55

44 53 21

FW



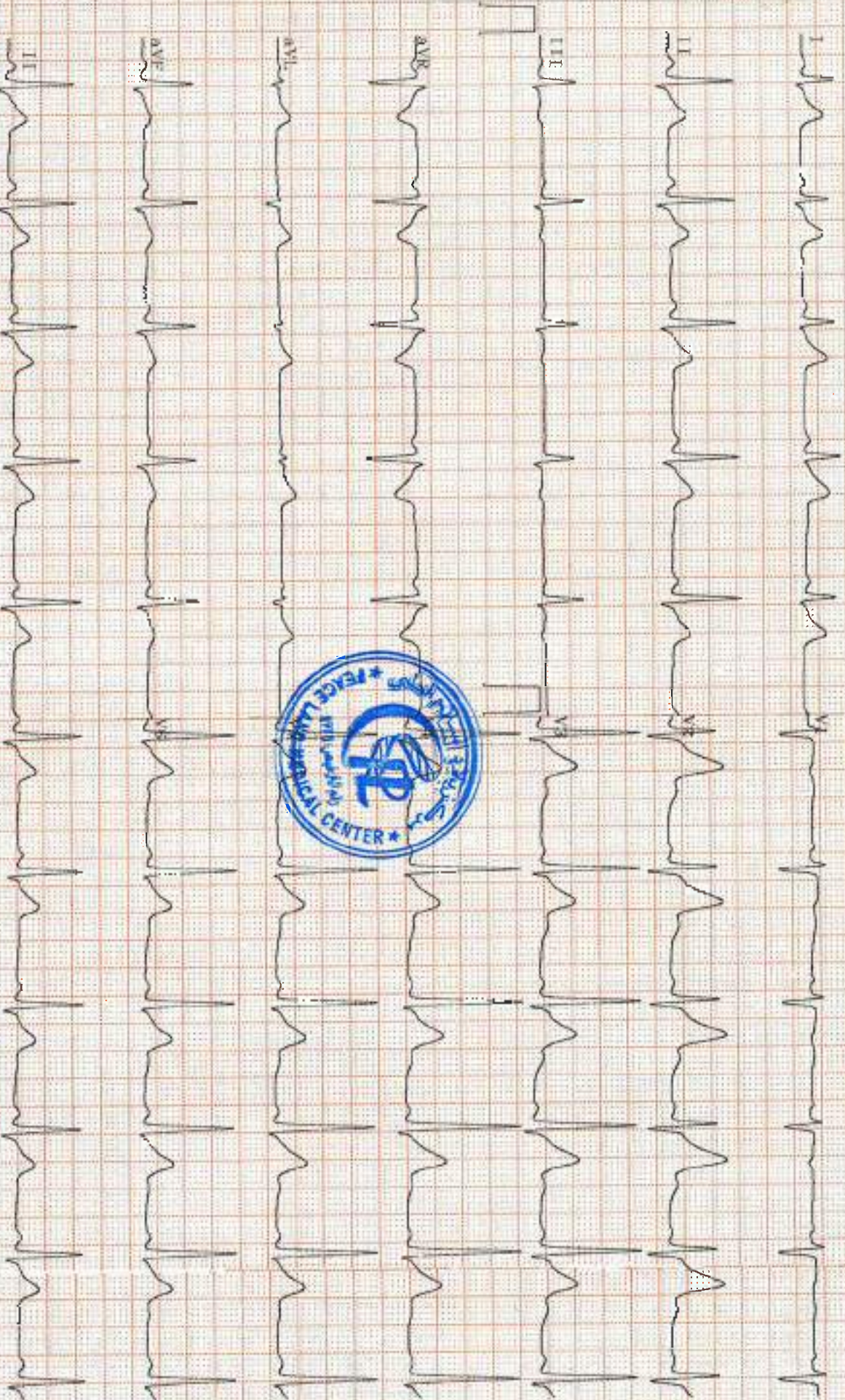

O. IHR- 100Hz, AC50Hz, ENG1

All Channels: 10, 0.0mV/mV, 25, 0mm/sec.

CARDIO-M Vers. 104.30 Medical Econet GbH



مركز بلاد السلام الطبي

Peace Land Medical Center

Name : MANJEET SINGH
Resident / Civil ID NO : 138164317
Company Name : TRUCK OMAN
Date : 05-10-2025

MANJEET SINGH
PID : 59262 Age 31Y Male B.No : 91855
SpecID : 100987 SERUM 05/10/25 0855

ECG REPORT

ECG COMMENTS:

- NORMAL SINUS RHYTHM
-
- NORMAL QRS COMPLEX
-
- NO SIGNIFICANT ST/T CHANGES



OTHER FINDINGS (IF ANY)



مركز بلاد السلام الطبي

Peace Land Medical Center

Epworth Screening Quest. for Sleep Apnoea

Employee Data		Date: 05-10-2025
Name: MANJEET SINGH		Department/Company: TRUCK OMAN
I. D No. 138164317	Tel # 79607941	Occupation: HDD

This questionnaire will help identify if you have any health condition which may need a more detailed medical assessment as part of your fitness to work determination. If you have any queries please contact your local Health Services staff. All information provided on this form and during consultations remains strictly confidential. When further clinical evaluation is required following completion of a screening questionnaire, the details should be recorded on Q1 and E1 forms.

How likely are you to fall asleep in the following situations? (use 0 to 3 score as shown below)

0	Would never doze
1	Slight chance of dozing
2	Moderate chance of dozing
3	High chance of dozing

☐ sitting and reading

☐ watching TV

☐ sitting inactive in a public place (e.g. theatre or meeting)

☐ as a passenger in the car for an hour without a break

☐ lying down to rest in the afternoon when circumstances permit

☐ sitting & talking with someone

☐ sitting quietly after lunch without alcohol

☐ in a car while stopped for a few minutes in traffic

Total ☐

MANJEET SINGH
PID: 59262 Age 31Y Male B.No: 81855

SpecID: 100907 SERUM 05/10/25 08:55

If you score a total of 15 or more you should seek advice from medical personnel on site before continuing to drive or operate machinery in the workplace

Declaration I MANJEET SINGH (Print Name) certify that to the best of my knowledge the above information supplied by me is true and correct.

Signature: [Signature] Date: 05-10-2025

PEACELAND MEDICAL CENTER AZAIBA

AUDIOMETRY REPORT

Name:
Age(y):
Sex:
Height (cm):
Weight(kg):
BMI:

MANJEET SINGH
NIC: 59262 Age 31Y Male B.No: 8053

Spec ID: 102987 SERUM 05/10/25 00:53

Aud

SIBELMED WSO

Test date: 05/10/2025
Reference: 59262
Technician:
Reason:
Origin:
Equipment: Sibel-sound DUQ
Device serial numb.: 534
Flash Version: 1.0



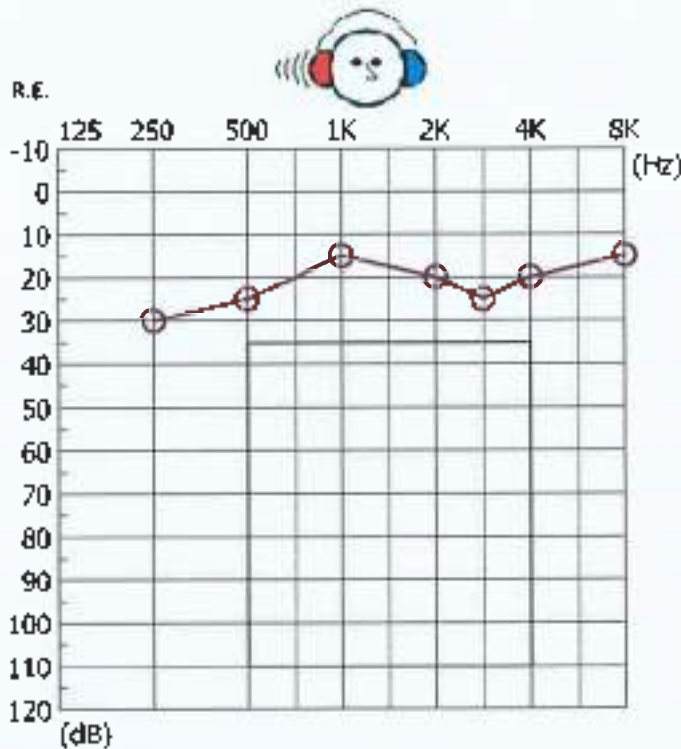

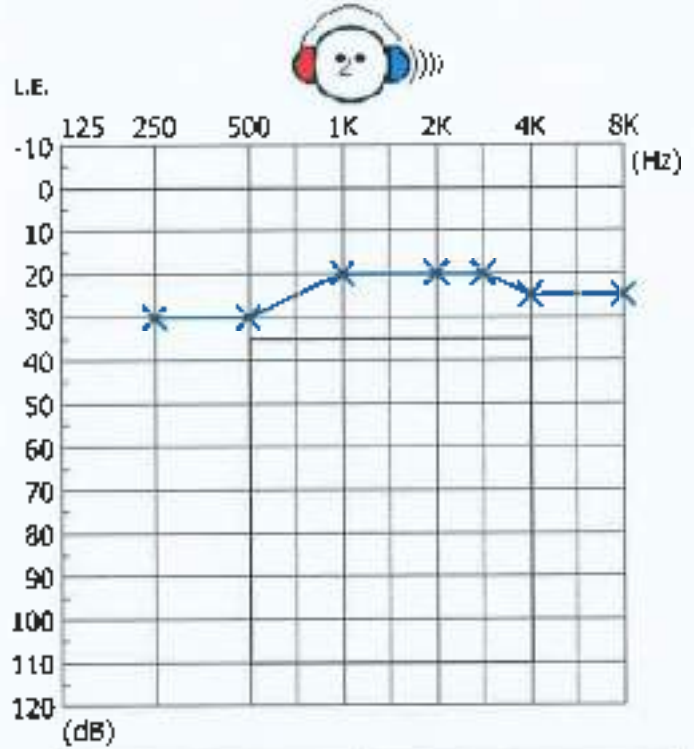

MINISTRY OF LABOUR AND SOCIAL AFFAIRS

	R.E.	L.E.
Hearing Loss (%)	0.0	0.0
Average dBs	21.2	22.5
Bilateral Loss (%)	0.0	

Right ear: Normal
Left ear: Normal

COMMENTS:



No Masking	R E	L E	With Masking	R E	L E
Air	○	×	Air	△	□
Bone	<	>	Bone	=	=
F. Field	∅	⊗			
No response	↻	↻			

Patient Id	Patient Name	Age/Sex	Procedure Date	Referring Dr
S9262	MANJEET SINGH	031 Y/M	05-10-2025	DR.HASHIM ABDALLAH

DIGITAL X-RAY CHEST PA VIEW**FINDINGS:**

Trachea and mediastinum in midline.

Both lung fields show normal bronchovascular markings.

Cardiothoracic ratio is within normal limits.

Both cardiophrenic and costophrenic angles are free.

Both domes of diaphragm are normally placed.

Bony ribcage and soft tissue structures appear normal.

IMPRESSION:

- NO ABNORMALITIES DETECTED




Dr. K. VIJAYAKUMAR
 MBBS, DMRD
 Radiologist
 MOH Lic No.: 7560

Dr. Kumaresan Vijayakumar
 MBBS, DMRD
 Radiologist
 MOH Lic No.: 7560



nmc specialty hospital, al-hail

P.O BOX : 613, Postal Code : 133
الـحـائل
24269222

Medical Report

Ref.No: 0040301/MED/NMC/2025

NAME: MANJEET SINGH			
AGE : 31.7	DOB : 02/14/1994	GENDER : M	NATIONALITY : INDIAN
FILE NO : 561 (2903)	ResidentCardNo : 118164517	Emp No :	

To Whom it may Concern

It is to inform that Mr MANJEET SINGH was found to have elevated lipids and liver enzymes during his work related health checkup done at Payer Land medical center in USA in 2023. This is apparently asymptomatic and not on any regular medicines. He has no previous history of liver disease. His USG shows fatty liver changes which can account for his elevated LFT. Now medications are being prescribed for hyperlipidemia and fatty liver along with advice regarding diet and life style modification. **NO ABSOLUTE CONTRAINDICATION FOR CONTINUING HIS WORK**

ON EXAMINATION:

INVESTIGATION:

DIAGNOSIS:

Fatty Liver, Mixed Hyperlipidemia

TREATMENT GIVEN:

FURTHER PLAN:

DR NISANTH KALLINKEEL
GENERAL MEDICINE

(Name with stamp)

Place : nmc specialty hospital, al-hail





nmc specialty hospital, al-hail

P.O BOX 613, Postal Code : 133 Al Hail Sultanate of Oman

SI No: 50811	Bill Date: 14/10/2025	Report Date: 14/10/2025 17:29:27
Patient Name: MAJID SINGH	Reg No: 50145603	
Age: 11Y	Gender: Male	Nationality: INDIA
Address:	Phone:	
Company: TRUCK COMPANY EQUIPMENT RENTAL LLC	Policy No:	
Certificate No:		
Regime: ULTRA SOUND ABDOMEN & PELVIS		
Referred Doctor:	Consultant Name: DR NISANTH KALLIYKELL	

U/S ABDOMEN PELVIS

The liver is normal in size, shape & shows Grade I fatty echotexture. Intrahepatic biliary and portal venous radicals are normal. No focal or diffuse lesion is seen in the liver.

Gall bladder is distended. No gallstone or other abnormality is seen in gall bladder. Common bile duct and portal vein are normal in course and caliber.

Pancreas is normal morphologically. No mass lesion or calcification is seen.

Spleen is unremarkable. There is no focal splenic lesion noted.

Right kidney:- are normal in size, shape, and position. Cortico-medullary differentiation is well maintained. No obvious mass lesion, calculus or hydronephrosis is seen.

Left kidney:- are normal in size, shape, and position. Cortico-medullary differentiation is well maintained. No obvious calculus, mass lesion, or hydronephrosis is seen.

Aorta and para-aortic region are normal. No lymphadenopathy is seen. No free fluid is seen in the abdomen.

Urinary bladder is empty.

Prostate cannot be evaluated due to empty urinary bladder.

Gaseous abdomen.

IMPRESSION:

- *Grade I fatty liver.*

Kindly correlate clinically and follow-up if necessary.

Dr. Anamika Chaturvedi

Specialist Radiologist (7709)

