

Medical Fitness Certificate

Name of the Examined employee: ZEESHAN SIDDIQUE

Age: 37

ID NUMBER:

Job Title:

Date of Medical Examination: 04.12.2023

Examining Physician:

Medical Centre: APOLLO HOSPITAL MUSCAT

Company:

Assessment Result:**Fit to work without restrictions**

This Certificate is valid for 3 years from the date of medical examination

Fitness Classifications:

- Fit to work without restrictions
- Fit to work with restriction
- Unfit to work Temporarily or Definitely

Restrictions List:

- R1: Unfit to work offshore, on marine vessels and in remote locations.
R2: Unfit for Lifting and strenuous efforts.
R3: Unfit to work in certain countries, check with geomarkethealth advisor.
R4: Unfit to work in jobs requiring precise color vision.
R5: Unfit to work in job with high level of noise.
R6: Unfit to work in high risk of malaria countries.
R7: Unfit to work in extreme heat.
R8: Unfit to work in extreme cold.
R9: Contact Geomarket health advisor/international medical coordinator – there exist specific restriction.
R10: Unfit to work for a temporarily of time until further notice.
R11: Unfit to work in jobs requiring good visual acuity (eg: driving company vehicle).
R12: Fit only for defined period of time (1, 3 or 6 months) and must be reassessed and fitness redefined.
R13: Unfit to drive company vehicle.
R14: Unfit to fly long haul flights.
R15: Unfit to work in heights and confined spaces.

Examining Physician Stamp and Signature

Hospital/Clinic Seal

Dipali Jesrani

Dr. DIPALI JESRANI
MEDICAL OFFICER
MOH Licence No: 19001
APOLLO HOSPITAL MUSCAT



CONFIDENTIAL MEDICAL TO BE COMPLETED BY THE EMPLOYEE

Med-check History Form		Name:	ZEESHAN SIDDIQUE		
		GN #			
Place of examination AHM	Date 4/12/23	Mobile #			
Age: 37	Nationality: PAKISTANI	Blood Group			
☒ Male ☐ Female	☒ Married ☐ Single ☐ Separated / Divorced	Number of children: 2			
DO YOU HAVE OR HAVE YOU HAD:- (Tick "Yes" or "No" column or put a (?) if uncertain exclude minor ailments.)					
	Y	N		Y	N
1. Sinus trouble		/	21. Cancer		/
2. Neck swelling/glands		/	22. Heart Disease		/
3. Difficulty in vision		/	23. Rheumatic fever		/
4. Any ear discharge		/	24. Abnormal heartbeat		/
5. Asthma/bronchitis		/	25. High blood pressure		/
6. Hayfever /other significant allergy		/	26. Stroke		/
7. Any skin trouble		/	27. Serious chest pain		/
8. Tuberculosis		/	28. Any blood disease		/
9. Shortness of breath		/	29. Kidney disease		/
10. Coughed/vomited blood		/	30. Blood in urine		/
11. Severe abdominal pain		/	31. Diabetes		/
12. Stomach ulcer		/	32. Headaches/migraine		/
13. Recurrent indigestion		/	33. Dizziness/fainting		/
14. Jaundice or hepatitis		/	34. Epilepsy		/
15. Gall bladder disease		/	35. Joints/spinal trouble		/
16. Marked change in bowel habits		/	36. Surgical operation		/
17. Blood in stools (motions)		/	37. Serious accident/fracture		/
18. Marked change in weight		/	38. Tropical disease		/
19. Varicose veins		/	39. Fear of heights		/
20. Lump in breast/arm/pit		/			
How much tobacco each day?		Average daily alcohol consumption			
Have you ever taken illicit drugs? ()					
FAMILY HISTORY: Diabetes () Tuberculosis () Epilepsy () Asthma () Eczema () Heart disease () High blood pressure () Stroke () Blood Disease () Cancer ()					
PLEASE READ THE FOLLOWING STATEMENT AND IF YOU AGREE KINDLY SIGN IT:- I declared these statements to be true to the best of my knowledge and belief and I agree that the result of this medical examination in general terms may be revealed to the Company's Doctors, and the details sent to them by the examining Doctor.					
Date: 4/12/23 Signature of Applicant: <i>Zeeshan</i>					

Schlumberger

CONFIDENTIAL MEDICAL

TO BE COMPLETED BY THE EXAMINING PHYSICIAN

PHYSICAL EXAMINATION IF ABNORMAL, PLEASE DETAIL

Visual Fields:		Color Vision:	N	
Speech:		Whisper test:		
Near Vision Right eye:	N/6	Near Vision Left eye:	N/6	
Distant Vision Left eye:	6/6	Distant Vision Right eye:	6/6	
Height:	160 cm	Weight:	69.3	BMI: 21.1
		BP:	124/83	Pulse: 74/mts
Body System/Organ	N	A	Abnormality if any	
Eyes and pupils	✓			
Ear/nose/throat	✓			
Teeth and mouth	✓			
Lungs and chest	✓			
Cardiovascular	✓			
Abdomen	✓			
Hernial orifices	✓			
Anus and rectum	✓			
Genito-urinary	✓			
Extremities	✓			
Musculoskeletal	✓			
Skin/varicose veins	✓			
Neurological	✓			
Mental fitness	✓			
Breast	✓			

TO BE COMPLETED BY THE EXAMINING PHYSICIAN

Name: <u>Zaeshan Siddique</u>	Age: <u>37</u>	Sex: <u>M</u>	Company	GIN
-------------------------------	----------------	---------------	---------	-----

Past Medical History:	Blood Group
-----------------------	-------------

Allergies:			
Vaccination	Date of Initial Injection	Booster Due Date	
Hepatitis A:			
Hepatitis B:			
Typhoid Fever			
Influenza			

Tests Results	
Audiogram:	<u>Normal</u>
DSU 5 Panel	<u>Negative</u>

ECG:	<u>NNL</u>
Chest X-Ray	<u>NNL</u>

Blood Investigations:					
RBCs	<u>5.63</u>	4.20-6.30 X10 ⁹ /L	SGOT	<u>25.10</u>	Male: 10-50 Female: 10-35 U/L
WBCs	<u>9.96</u>	4.0-11.0X10 ⁹ /L	SGPT	<u>26.00</u>	Male: Up to 41 Female: 10-35 U/L
NEUTRO	<u>56.00</u>	37-72%	GGT	<u>21.10</u>	0-50 U/L
EOSINO	<u>2.70</u>	0-6%	FBS:		60-110 mg/dl
BASO	<u>0.40</u>	0-1%	CHOLESTEROL:	<u>140.70</u>	Up to 200 mg/dl
LYMPHO	<u>33.60</u>	10-58%	HDL	<u>39.40</u>	20-60 mg/dl
MONO	<u>7.30</u>	0-14%	LDL	<u>64.66</u>	Up to 130 mg/dl
HEMATOCRIT	<u>47.20</u>	37-51%	TRIGLYCERIDES	<u>183.20</u>	35-175 mg/dl
HEMOGLOBIN	<u>16.30</u>	Male: 13.5-18.0 Female: 11.5-16.0 g/dl	CREATININE		Male: 0.7-1.2 mg/dl Female: 0.5-0.9 mg/dl
ESR	<u>05</u>	Male: 0-10 mm/hr Female: 0-20 mm/hr	URIC ACID		Male: 3.6-7.7 mg/dl Female: 2.5-6.8 mg/dl

Urine Analysis			
Blood	<u>Negative</u>	Sugar	<u>Negative</u>
Albumin	<u>Negative</u>	Others	<u>Negative</u>

Stool Analysis			
Parasites	<u>NL</u>	Blood:	<u>NL</u>

Comments	
----------	--

Examining Physician:

Dipali Jesrani

Hospital/Clinic Seal



Schlumberger-Private

DEPARTMENT OF LABORATORY SERVICES

File No: 0400753
Name: ZEESHAN SIDDIQUE

Address:
Gender: M Age: 37 Y Nationality: PAKISTANI
GSM No.: 91786120 ID Card No.: 123306827
Doctor: DR. LABEEB K ABDO

Report No: 0584808
Sample Date: 04/12/2023 Time: 10:08
Received Date: 04/12/2023 Time: 10:08
Report Date: 04/12/2023 Time: 11:37
Bill No: 1195367 Bill Date: 04/12/2023
Company: TRUCK OMAN LLC

INVESTIGATION	RESULT	REFERENCE RANGE
TRUCK OMAN PRE-EMPLOYMENT CHECK UP		
Fasting Blood Glucose	98.20 mg/dL	Normal: <100 mg/dl Prediabetes: 100-125 mg/dl Diabetes: 126 mg/dl or higher
ESR	05 mm/hr	Male : 0-10 mm/hour Female: 0-20 mm/hour
S.Creatinine	0.76 mg/dL	Male : 0.7 - 1.2 mg/dl Female : 0.5 - 0.9 mg/dl
Sickle cell Screen test	Negative	
CBC		
WBC COUNT	9.96 $10^3/uL$	4.0-11.0 $10^3/mm^3$
RBC	5.63 $10^6/uL$	4.20 - 6.30 $10^6/uL$
HGB	16.30 g/dl	male 13.5 -18.0 g/dl female 11.5 -16.0 g/dl
HCT	47.20 %	37.0 - 51.0 %
MCV	83.80 fL	80.0 - 97.0 fL
MCH	29.00 pg	26.0 - 32.0 pg
MCHC	34.50 g/dL	31.0 - 36.0 g/dL
RDW	13.20 %	11.0 - 14.5 %
NEUT#	5.57 $10^3/uL$	1.50 - 7.00 $10^3/uL$
LYMPH#	3.35 $10^3/uL$	0.60 - 4.10 $10^3/uL$
MONO#	0.73 $10^3/uL$	0.00 - 0.70 $10^3/uL$
EOS#	0.27 $10^3/uL$	0.00 - 0.40 $10^3/uL$
BASO#	0.04 $10^3/uL$	0.00 - 0.10 $10^3/uL$
NEUT%	56.00 %	37.0 - 72.0 %

Reported By:

[Signature]

AJMAL

Lab Technologist

MOH License No: 13772

Printed at: 04/12/2023 11:58:19 AM

Verified By:

[Signature]

Dr. Mohammed Atif Syed
Specialist Pathologist

MOH License No: 20491

Page: 1 of 5

DEPARTMENT OF LABORATORY SERVICES

File No: 0400753
Name: ZEESHAN SIDDIQUE

Address:
Gender: M Age: 37 Y Nationality: PAKISTANI
GSM No.: 91786120 ID Card No.: 123306827
Doctor: DR. LABEEB K ABDU

Report No: 0584808
Sample Date: 04/12/2023 Time: 10:08
Received Date: 04/12/2023 Time: 10:08
Report Date: 04/12/2023 Time: 11:37
Bill No: 1195367 Bill Date: 04/12/2023
Company: TRUCK OMAN LLC

INVESTIGATION	RESULT	REFERENCE RANGE
LYMPH%	33.60 %	10.0 - 58.5 %
MONO%	7.30 %	0.0 - 14.0 %
EOS%	2.70 %	0.0 - 6.0 %
BASO%	0.40 %	0.0 - 1.0 %
PLATELET	284.00 $10^3/uL$	140 - 440 $10^3/uL$
LFT		
Total Bilirubin	0.52 mg/dL	Up to 1.1 mg/dL
Direct Bilirubin	0.09 mg/dL	Up to 0.3 mg/dL
Indirect Bilirubin	0.43 mg/dL	0.2 - 0.8 mg/dL
AST (SGOT)	25.10 U/L	Men : 10 - 50 U/L Female : 10 - 35 U/L
ALT (SGPT)	26.00 U/L	Men : Up to 41 U/L Female : 10 - 35 U/L
ALP	94.10 U/L	Men : 40 - 129 U/L Female : 35 - 104 U/L
Total Protein	7.50 g/dL	6.6 - 8.7 g/dL
Albumin	4.40 g/dL	3.4 - 4.8 g/dL
Globulin	3.1 g/dL	1.8 - 3.6 g/dL
GGT	21.10 U/L	0 - 50 U/L
A:G Ratio	1.419354	1.1-1.8
LIPID PROFILE		
Total Cholesterol	140.70 mg/dL	< 200 mg/dL
Triglyceride	183.20 mg/dL	<150 mg/dl
HDL Cholesterol	39.40 mg/dl	>45 mg/dl

Reported By:



AJMAL

Lab Technologist

MOH License No: 13772

Printed at: 04/12/2023 11:58:19 AM

Verified By:



Dr. Mohammed Atif Syed
Specialist Pathologist

MOH License No: 20491

Page : 2 of 5

DEPARTMENT OF LABORATORY SERVICES

File No: 0400753
Name: ZEESHAN SIDDIQUE
Address:
Gender: M **Age:** 37 Y **Nationality:** PAKISTANI
GSM No.: 91786120 **ID Card No.:** 123306827
Doctor: DR. LABEEB K ABDU

Report No:	0584808		
Sample Date:	04/12/2023	Time:	10:08
Received Date:	04/12/2023	Time:	10:08
Report Date:	04/12/2023	Time:	11:37
Bill No:	1195367	Bill Date:	04/12/2023
Company:	TRUCK OMAN LLC		

INVESTIGATION	RESULT	REFERENCE RANGE
LDL Cholesterol	64.66 mg/dl	<100 mg/dl
Total Chol/HDL Chol ratio	3.57	Desirable < 4
URINE DRUG SCREEN		
Amphetamine (AMP)	Negative	Negative
Barbiturates (BAR)	Negative	Negative
Cocaine (COC)	Negative	Negative
Morphine (MOR)	Negative	Negative
Marijuana (THC)	Negative	Negative
URINE ROUTINE ANALYSIS		
Physical		
Quantity	30 ml	
Colour	Pale Yellow	Pale yellow
Sp. Gravity	1.015	1.003-1.035
pH	5	5-9
Appearance	Clear	Clear
Chemical		
Glucose	Negative	Negative
Protein	Negative	Negative
Ketones	Negative	Negative
Blood / haemoglobin	Negative	Negative
Bilirubin	Negative	Negative
Urobilinogen	Normal	Normal
Nitrite	Negative	Negative
Leucocytes	Negative	Negative

Reported By:

Alfred

AJMAL

Lab Technologist

MOH License No: 13772

Printed at: 04/12/2023 11:58:19 AM

Verified By:

John

Dr. Mohammed Atif Syed
Specialist Pathologist

MOH License No: 20491

DEPARTMENT OF LABORATORY SERVICES

File No: 0400753
Name: ZEESHAN SIDDIQUE

Address:
Gender: M Age: 37 Y Nationality: PAKISTANI
GSM No.: 91786120 ID Card No.: 123306827
Doctor: DR. LABEEB K ABDO

Report No: 0584808
Sample Date: 04/12/2023 Time: 10:08
Received Date: 04/12/2023 Time: 10:08
Report Date: 04/12/2023 Time: 11:37
Bill No: 1195367 Bill Date: 04/12/2023
Company: TRUCK OMAN LLC

INVESTIGATION	RESULT	REFERENCE RANGE
---------------	--------	-----------------

Microscopic Examination

Pus Cells	2 - 3 Cells/hpf	0-5 cells/hpf
RBC	NIL cells/hpf	0-2 cells/hpf
Epithelial Cells	0 - 2 Cells/hpf	0-8 cells/hpf
Casts	Absent	Absent
Crystals	Absent	Absent
Others	Absent	Absent

STOOL ROUTINE ANALYSIS

PHYSICAL

Colour	Brownish	Yellowish Brown
Consistency	Well Formed	Well Formed
Reaction	Alkaline	Acidic
Adult Worms	Absent	Absent

MICROSCOPIC

Ova:	Absent	Absent
Cyst:	Absent	Absent
Pus Cells:	0-2 Cells/hpf	Few
RBCs	Absent Cells/hpf	Absent
Epithelial cells	Few Cells/hpf	Few
Trophozoites	Absent	Absent
Larvae	Absent	Absent
Eggs	Absent	Absent
Worms	Absent	Absent
Fat globules	Absent	Absent

Reported By:



AJMAL

Lab Technologist

MOH License No: 13772

Printed at: 04/12/2023 11:58:19 AM

Verified By:



Dr. Mohammed Atif Syed

Specialist Pathologist

MOH License No: 20491

Page: 4 of 5

DEPARTMENT OF LABORATORY SERVICES

File No: 0400753
Name: ZEESHAN SIDDIQUE
Address:
Gender: M **Age:** 37 Y **Nationality:** PAKISTANI
GSM No.: 91786120 **ID Card No.:** 123306827
Doctor: DR. LABEEB K ABDU

Report No:	0584808		
Sample Date:	04/12/2023	Time:	10:08
Received Date:	04/12/2023	Time:	10:08
Report Date:	04/12/2023	Time:	11:37
Bill No:	1195367	Bill Date:	04/12/2023
Company:	TRUCK OMAN LLC		

INVESTIGATION	RESULT	REFERENCE RANGE
Vegetable cells	Present	Present

Remarks and comments - Sick cell screen test:

1. A False negative solubility test result may occur with blood taken from severe anemic patients or if the proportion of Hb-S is less than 20 % or following blood transfusion.
2. A False positive result may be caused by the presence of abnormal plasma proteins or when patient is receiving parenteral nutrition.
3. This test provides only a preliminary screening result, Hb HPLC must be used to obtain a confirmed results.
4. There is a possibility that an interfering substance in the specimen may cause erroneous results.

Urine drug screen

Method:

Rapid Chromatographic Immunoassay

Interpretation:

Negative: The drug concentration is below the designated cut off levels for the particular drug tested

Positive: The drug concentration is greater the designated cut off levels for the particular drug tested

Remarks and comments - Urine drug screen

1. Multi-Drug Rapid Test Panel (Urine) provides only qualitative, preliminary analytical results.
2. A secondary analytical method must be used to obtain a confirmed result.
3. Gas chromatography/mass spectrometry (GC/MS) is the preferred confirmatory method.
4. This test does not distinguish between drug abuse and certain medications
5. A positive result may be obtained from certain foods or food supplements.

Reported By:

Alfred

AJMAL

Lab Technologist

MOH License No: 13772

Printed at: 04/12/2023 11:58:19 AM

Verified By:

[Signature]

Dr. Mohammed Atif Syed
Specialist Pathologist

MOH License No: 20491

Page : 5 of 5

AUDIOGRAM EXAMINATION SHEET

FILE NO: 100753

BILL NO:

DATE: 4/12/23

NAME: ZEESHAN SIDDIQUE

AGE / SEX: 9 / M

COMPANY: TRUCK OMAN

DOB:

CONSULTANT (REF):



WEBER					

						SPECIAL TESTS			
dBHL	PTA	SRT	SIS(%)	MCL	UCL	SISI	TDT	MLB/BLB	OAE
RIGHT									
LEFT									

INTERPRETATION :

RIGHT : HEARING SENSITIVITY WITHIN NORMAL LIMITS

LEFT : HEARING SENSITIVITY WITHIN NORMAL LIMITS WITH HIGH FREQUENCY SLOPING

RECOMMENDATION :

USE EAR PROTECTIVE DEVICES (EAR PLUGS)

SIKKU SOMAN
AUDIOLOGIST
MOH Licence No. 18998
Apollo Hospital Muscat

ID:

400755
ZEE SHAN

SIDDIQVE

Height: 0 cm Weight: 0 kg BP: 0/0 mmHg

Unknown - (-) Unknown

Med:
Tech:
Note:

Age - 34 y/m

04/12/2023 11:17:24
 HR: 74 bpm
 PR: 152 ms
 QRS: 86 ms
 QT/QTc: 368/393 ms
 QTcB: 409 ms
 QTcF: 395 ms

RM-5V: 1.36/0.99 mV
 Sok-Lyon: 2.34 mV
 Axis: 60/24/37°



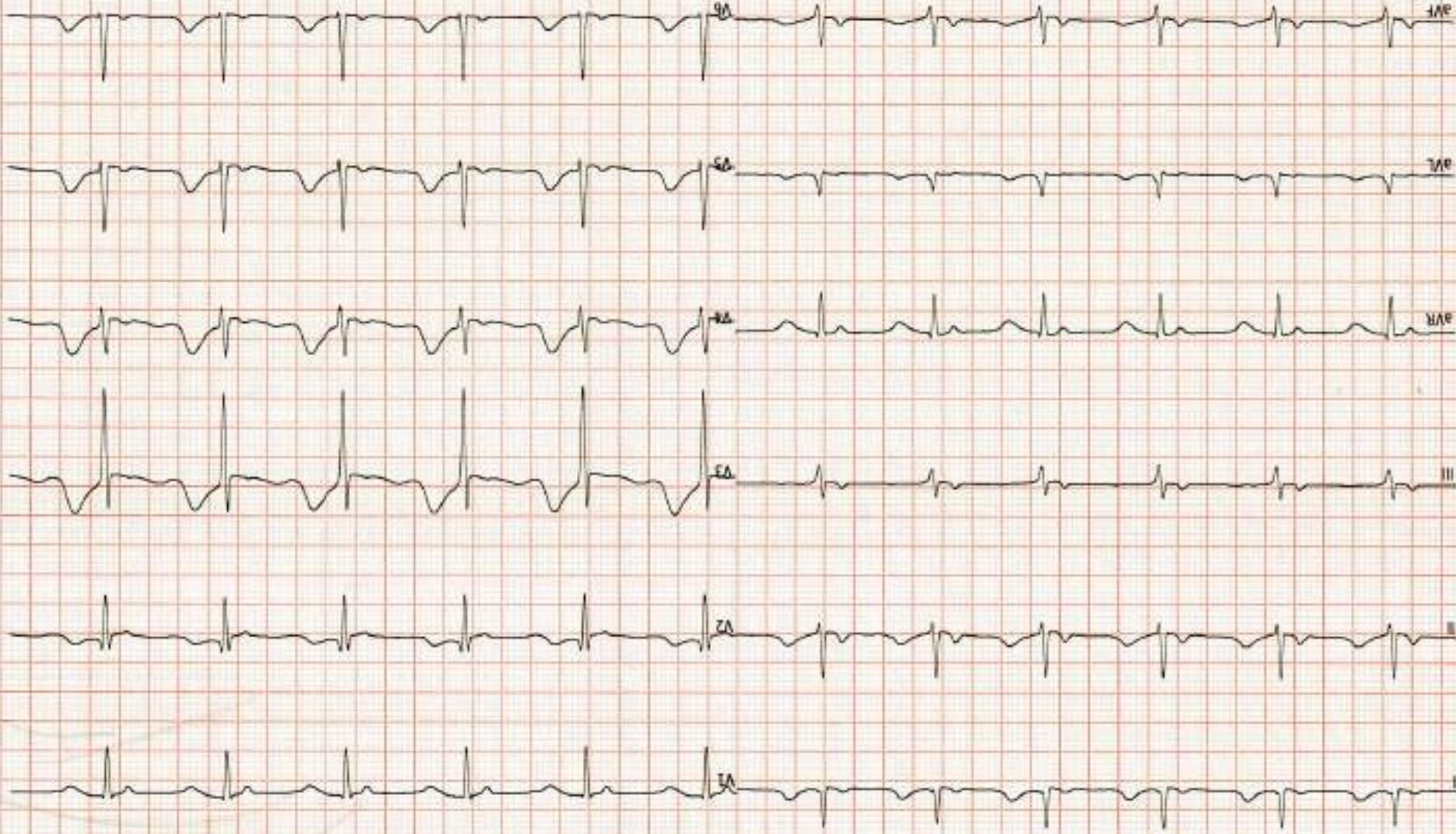

RADIOLOGY

SI No: 22557			Date: 04/12/2023
Patient Name: ZEESHAN SIDDIQUE		Reg No: 400753	Bill No:
Age: 37 Y	Gender: Male	Nationality: PAKISTANI	Phone:
Address: al-ghala			
Company: TRUCK OMAN LLC		Policy No:	
Certificate No:		Consultant Name: DR. LABEEB K ABDU	
Region: CHEST PA			

RADIOGRAPH CHEST PA VIEW

OBSERVATION : Allowing for the rotation and mid inspiratory film
Trachea appears to be in mid line.

Bilateral lung fields appear clear. No mass lesion or opacification.

Bilateral costophrenic and cardiophrenic angles appear normal.

Bilateral hilum appears symmetrical and normal in size.

Cardiac silhouette appears within normal limits.

Bony thoracic appears normal.

No Soft tissue mass or calcification can be seen

IMPRESSION:

Unremarkable chest radiograph

Please correlate clinically & other investigation.

Please note: This is a imaging study and has its own limitations. This is a opinion based on image interpretation and it is not a diagnose on itself. Impression should be considered as professional opinion & correlated with clinical evidence ,reconfirmed by further investigations and relevant data as indicated .If possible the findings should be reconfirmed on higher resolution imaging, special sections and sequences and with other modalities.

DR. REKHA
RADIOLOGIST