



Al Nile
Medical Complex
مجمع النيل الطبي

Name of the Examined : Mr. IMRAN KHAN

Age : 33yrs/M

ID Number: 106704813

Job Title: DRIVER

Date of medical Examination: 24/08/2024

Examining physician: DR. BASSIL ALI

Medical centre: AL NILE MEDICAL CENTER

Company: TRUCK OMAN

Assessment Results

Fit to work without restrictions

The certificate is valid for 2 years from the date of medical examination

Fitness classifications :

- Fit to work without restrictions
- Fit work with restrictions
- Unfit to work temporarily or definitely

FIT

Restrictions list :

R1: Unfit to work offshore, on marine vessels and in remote locations.

R2: Unfit for Lifting and strenuous efforts.

R3: Unfit to work in certain countries, check with geomarkethealth advisor.

R4: Unfit to work in jobs requiring precise color vision.

R5: Unfit to work in job with high level of noise.

R6: Unfit to work in high risk of malaria countries.

R7: Unfit to work in extreme heat.

R8: Unfit to work in extreme cold.

R9: Contact Geomarket health advisor/international medical coordinator - there exist specific restriction.

R10: Unfit to work for a temporarily of time until further notice.

R11: Unfit to work in jobs requiring good visual acuity (eg: driving company vehicle).

R12: Fit only for defined period of time (1, 3 or 6 months) and must be reassessed and fitness redefined.

R13: Unfit to drive company vehicle.

R14: Unfit to fly long haul flights.

R15: Unfit to work in heights and confined spaces.

Examining physician stamp and signature



CONFIDENTIAL MEDICAL TO BE COMPLETED BY THE EMPLOYEE

Med - check History form		Name:	IMRAN KHAN		
		GIN:			
Place of examination	Date	Mobile: 79136585			
	22/08/2024				
Age: 33 yrs	Nationality: PAKISTANI	Blood Group			
☒ Male ☐ Female	☒ Married ☐ Single ☐ Separated / Divorced	Number Of Children: 1			
Do You Have You Had: (Tick "Yes" or "No" column or put a (?) if uncertain exclude minor ailments.)					
	Y	N		Y	N
1-SINUS TROUBLE		✓	21- CANCER		✓
2- NECK SWELLING / GLANDS		✓	22- HEART DISEASE		✓
3-DIFFICULTY IN VISION		✓	23- RHEUMATIC FEVER		✓
4- ANY EAR DISCHARGE		✓	24- ABNORMAL HEARTBEAT		✓
5-ASHMA / BRONCHITIS		✓	25- HIGH BLOOD PRESSURE		✓
6- HAYFEVER / OTHER SIGNIFICANT ALLERGY		✓	26- STROKE		
7-ANY SKIN TROUBLE		✓	27- SERIOUS CHEST PAIN		✓
8- TUBERCULOSIS		✓	28-ANY BLOOD DISEASE		✓
9- SHORTNESS OF BREATH		✓	29- KIDNEY DISEASE		✓
10 - COUGHED / VOMITED BLOOD		✓	30 - BLOOD IN URINE		✓
11 -SEVERE ABDOMINAL PAIN		✓	31- DIABETES		✓
12- STOMACH ULCER		✓	32-HEADACHES / MIGRAINE		✓
13-RECURRENT INDIGESTION		✓	33-DIZZINESS / FAINTING		✓
14-JAUNDICE OR HEPATITIS		✓	34- EPILEPSY		✓
15 - GALL BLADDER DISEASE		✓	35- JOINTS / SPINAL TROUBLE		✓
16- MARKED CHANGE IN BOWEL HABITS		✓	36-SURGICAL OPERATION		✓
17- BLOOD IN STOOLS (MOTIONS)		✓	37-SERIOUS ACCIDENT / FRACTURE		✓
18 - MARKED CHANGE IN WEIGHT		✓	38- TROPICAL DISEASE		✓
19 -VARICOSE VEINS		✓	39- FEAR OF HEIGHTS		✓
20 - LUMP IN BREAST / ARMPIT		*			
HOW MUCH TOBACCO EACH DAY?		AVERAGE DAILY ALCOHOL CONSUMPTION			
HAVE YOU EVER TAKEN ELICITED DRUGS ? ()					
FAMILY HISTORY: DIABETES () TUBERCULOSIS () EPILEPSY () ASTHMA () ECZEMA ()					
HEART DISEASE () HIGH BLOOD PRESSURE () STROKE () BLOOD DISEASE () CANCER ()					
PLEASE READ THE FOLLOWING STATEMENT AND IF YOU AGREE KINDLY SIGN IT :-					
I DECLARED THESE STATEMENTS TO BE TRUE TO THE BEST OF MY KNOWLEDGE AND BELIEF AND I AGREE THAT THE RESULT OF THIS MEDICAL EXAMINATION IN GENERAL TERMS MAY BE REVEALED TO THE COMPANYS DOCTORS, AND THE DETAILS SENT TO THEM BY THE EXAMINING DOCTOR.					
DATE: 22/08/24					
SIGNATURE OF APPLICANT:					
Imran					



VISUAL FIELDS:	3/20	COLOR VISION:	Normal
SPEECH:	Normal	SHISPER TEST:	Normal
NEAR VISION RIGHT EYE:	Normal	NEAR VISION LEFT EYE:	Normal
DISTANT VISION LEFT EYE:	Normal	DISTANT VISION RIHT EYE:	Normal
HEIGHT:	164	WEIGHT:	73
		BMI:	27
		BP:	120/80
		PULSE:	82

BODY SYSTEM / ORGAN	N	A	ABNORMALITY IF ANY
EYES AND PUPILS	N		
EAR/ NOSE/ THROAT	N		
TEETH AND MOUTH	N		
LUNGS AND CHEST	N		
CARDIOVASCULAR	N		
ABDOMEN	N		
HERNIAL ORIFICES	N		
ANUS AND RECTUM	N		
GENITO - URINARY	N		
EXTREMITIES	N		
MUSCULOSKELETAL	N		
SKIN / VARICOSE VIENS	N		
NEUROLOGICAL	N		
MENTAL FITNESS	N		
BREAST	N		



CONFIDENTIAL MEDICAL
TO BE COMPLETED BY THE EXAMINING PHYSICIAN

NAME: IMRAN KHAN	AGE 33	SEX M	COMPANY	GIN
			TRUCK OMAR	

PAST MEDICAL HISTORY		BLOOD GROUP A Positive	
ALLERGIES: Nil			
VACCINATION	Unknown	DATE OF INITIAL INJECTION	BOOSTER DUE DATE
HEPATITIS A			
HEPATITIS B			
TYPHOID FEVER			
INFLUENZA			

TESTS RESULTS	
AUDIOGRAM:	Normal limits
DSU 5 PANEL	

ECG	Normal
CHEST X-RAY	Normal

BLOOD INVESTIGATIONS					
RBCS	5.48	4.20-6.30*10 ⁶ /UL	SGOT	47.8	MALE:10-50 FEMALE:10-35U/L
WBCS	8.39	4.0-11.0*10 ³ /UL	SGPT	83.5	MALE:UP TO 41 FEMALE:10-35U/L
NEUTRO	66%	37-72%	GGT		0-50U/L
EOSINO	6%	0-6%	FBS	5.7	60-110 MG/DL
BAO	0.1%	0-2%	CHOLESTEROL	188.6	UP TO 200 MG/DL
LYMPHO	23%	20-58%	HDL	68.96	20-80 MG/DL
MONO	6%	0-14%	LDL	100	UP TO 130 MG/DL
HEMATOCRIT		37-51%	TRIGLYCERIDES	248.6	35-175 MG/DL
HEMOGLOBIN	13.9	MALE:13.5-18.0 FEMALE:11.5-16.0G/DL	CREATININE	1.14	MALE:0.7-1.2 MG/DL FEMALE:0.5-0.9MG/DL
ESR		MALE:0-10 MM/HR FEMALE:0-20 MM/HR	URIC ACID		MALE:3.6-7.7 MG/DL FEMALE:2.5-6.8 MG/DL

URINE ANALYSIS			
BLOOD	Nil	SUGAR	Nil
ALBUMIN	Nil	OTHERS	
STOOL ANALYSIS			
PARASITES	Nil	BLOOD	

COMMENTS

EXAMINING PHYSICIAN

د. براءه الحكيمة
Dr. BARRA AL HAKIEM
General Practitioner





Patient Id : Mr. IMRAN KHAN (33 Y/M)
Name : 

Consultant : 
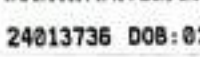

24013736 DOB: 01/01/1991

Age / Gender : 33y / M
Report Date : 22/08/24



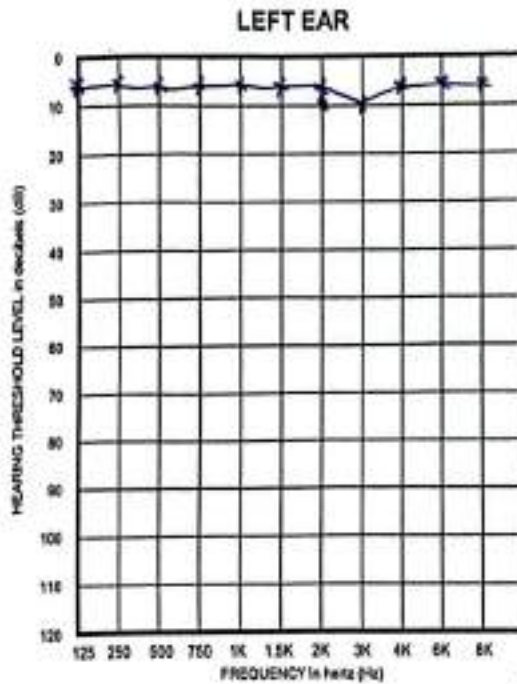

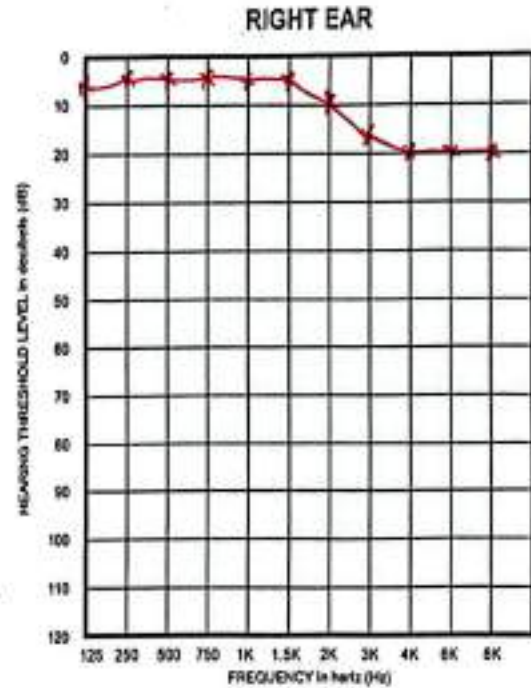

PURE TONE AVERAGE (500-1000-2000 Hz)		
Ear	Air	Bone
RIGHT		
LEFT		

Provisional Diagnosis: Bilateral hearing sensitivity is within normal limits.



   Signature Audiologist

P.O. Box, 300
Muscat, P.C. 611
Sultanate of Oman
Al Nile Medical Complex

د. محمد بن
الرحمن بن
سلطنة عمان
مجمع النيل الطبي

سلطنة عُمان
SULTANATE OF OMAN

RESIDENT CARD

قائمة
مقيم

الرقم القياسي
تاريخ الانتهاء
تاريخ الميلاد
مكان الميلاد
الاسم
المهنة
عمل بدون مرافقين

106704813
20/09/2025
01/01/1991
باكستان
امران خان
رائد فاعلة (فريلة)
عمل بدون مرافقين ليد شركة فولد جين فاعلة معدات في د م

1067048130523238

Amran Khan
Signature

شعب

1.1



C.R.NO.1128642, P.O.BOX:300, NIZWA - 611
Phone: 25426665 ,25426228 Whatsapp:94146648
Instagram:https://www.instagram.com/alnile medical

File No : 24013736

Pres. No : 448716

Phar.Req:

Serv.Req: 052840

تقرير طبي
Medical Report

Name : IMRAN KHAN - Male - 33 (Y)

Date 24/08/2024

Vitals:

TEMPERATURE (CELSIUS)	36.6 celcius
PULSE	85
BLOOD PRESSURE	
Systolic	128
Diastolic	71

Visit:

referred by the GP for evaluation of fitness to job after he is found to have deranged LFTs,

PMH: unremarkable, Social Hx: non-smoker, non-alcoholic, he works as a driver and takes high crabs and high fat meals, FH: unremarkable.

the patient is totally asymptomatic and the Systemic, no exertional symptoms,

PE: resp and CVS are WNL, ABD: soft nontender, no masses appreciated

INV: USG-ABD: increased liver parenchymal echogenicity and pelvis located left kidney with normal structure

conclusion: Non-alcoholic liver steatosis

management:

low carb low fat diet

Weight reduction

metformin 500mg tab OD x3months

review after 3 months for reevaluation

Investigation and Radiology:

USG ABDOMEN AND PELVIS

DR. BASSEL ALI AL RATEL

Reg Number : 19770



Please Do Not Substitute Medication Without Prior Approval Of The Prescriber.



SID NO. : 01033925
Patient ID : 24013736
Name : Mr. IMRAN KHAN
Age / Gender : 33 Y / Male
Referrer : TRUCK OMAN
Consultant : Dr.Barea Al Hakim



Page : 1 of 1

Collection Date & Time : 22/08/2024 09:13:46
Received Date & Time : 22/08/2024 09:54:42
Reported Date & Time : 24/08/2024 12:00:34

National ID : 106704813

Nationality

: PAKISTAN

Final Test Report

Test Name (Method/Specimen)	Result	Biological Reference
HAEMATOLOGY		
SCHLUMBERGER FITNESS TO WORK EDTA/Serum		
SICKLING TEST	Negative	NEGATIVE

Hajer Muhammad Hussin
Technician
MOH License No 9245





SID NO. : 01033925
Patient ID : 24013736
Name : Mr. IMRAN KHAN
Age / Gender : 33 Y / Male
Referrer : TRUCK OMAN
Consultant : Dr. Barea Al Hakim



Page : 1 of 5

Collection Date & Time : 22/08/2024 09:13:46
Received Date & Time : 22/08/2024 09:54:42
Reported Date & Time : 22/08/2024 11:04:48

National ID : 106704813

Nationality

: PAKISTAN

Partial Test Report

Test Name (Method/Specimen)	Result	Biological Reference
ALLERGY & IMMUNOLOGY		
SCHLUMBERGER FITNESS TO WORK EDTA/Serum		
DRUG SCREENING-10 Urine		
Amphetamine	NEGATIVE	NEGATIVE
Barbiturates	NEGATIVE	NEGATIVE
Cocaine	NEGATIVE	NEGATIVE
Marijuana	NEGATIVE	NEGATIVE
Morphine	NEGATIVE	NEGATIVE
SEROLOGY		
SCHLUMBERGER FITNESS TO WORK EDTA/Serum		
Gamma-Glutamyltransferase (GGT)	46 U/L	5 - 36
BIOCHEMISTRY		
SCHLUMBERGER FITNESS TO WORK EDTA/Serum		
BLOOD SUGAR FASTING	5.7 mmol/l	3.3 - 6.1
CREATININE	1.14 mg/dl	Male: 0.7-1.4 mg/dl Female: 0.6-1.1mg/d
BILIRUBIN (DIRECT)	0.146 mg/dl	Up To: 0.3
BILIRUBIN (INDIRECT)	0.224 mg/dl	0.2 - 0.8
BILIRUBIN TOTAL	0.37 mg/dl	UP TO 1.1
SGOT	47.8 U/L	Upto 40
SGPT	83.5 U/L	less than 41


Hajer Muhammad Hussin
Technician
MOH Licence No 0345





SID NO. : 01033925
Patient ID : 24013736
Name : Mr. IMRAN KHAN
Age / Gender : 33 Y / Male
Referrer : TRUCK OMAN
Consultant : Dr.Barea Al Hakim



Page : 2 of 5

Collection Date & Time : 22/08/2024 09:13:46
Received Date & Time : 22/08/2024 09:54:42
Reported Date & Time : 22/08/2024 11:04:48

National ID : 106704813

Nationality

: PAKISTAN

Partial Test Report

Test Name (Method/Specimen)	Result	Biological Reference
ALKALINE PHOSPHATASE	79.0 U/L	1 DAY: <250 2-5 DAYS: <231 6 DAYS -6 M: <449 7 M-1 YR: <462 1-3 YRS: <281 4-6 YRS: <269 7-12 YRS: <300 MALE(13-17 YRS): <187 FEMALE(13-17 YRS): <390 MALE(17 + YRS): 35-104 FEMALE(17+ YRS): 40-129
TOTAL PROTEIN	7.6 g/dL	6.6 - 8.7
ALBUMIN	4.64 g/dL	3.5 - 5.2
GLOBULIN	2.96 g/L	2.0-3.9
LIPID PANEL		
TRIGLYCERIDE	248.6 mg/dl	male: 40-160 mg/dl female: 35-135 mg/dl
CHOLESTEROL	198.6 mg/dl	<200 mg/dl
HDL CHOLESTEROL	48.96 mg/dl	40-60
LDL CHOLESTEROL	100.0 mg/dl	UP TO 150 mg/dl
CLINICAL PATHOLOGY		
SCHLUMBERGER FITNESS TO WORK EDTA/Serum		
URINE ANALYSIS Microscopy/Urine		
Physical		
Color	Yellow	
Transparency	Clear	
Chemical		
Specific Gravity	1.030	


Hajer Muhammad Hussin
Technician
MOH License No 9245





SID NO. : 01033925
Patient ID : 24013736
Name : Mr. IMRAN KHAN
Age / Gender : 33 Y / Male
Referrer : TRUCK OMAN
Consultant : Dr.Barea Al Hakim



Page : 3 of 5

Collection Date & Time : 22/08/2024 09:13:46

Received Date & Time : 22/08/2024 09:54:42

Reported Date & Time : 22/08/2024 11:04:48

National ID : 106704813

Nationality

: PAKISTAN

Partial Test Report

Test Name (Method/Specimen)	Result	Biological Reference
PH	Acidic	
Glucose	NIL	
Acetone	NIL	
Bilirubin	NIL	
Blood	NIL	
Urobilinogen	NIL	
Protein	NIL	
Nitrate	NIL	
Microscopic		
Leukocytes	NIL	
Pus Cells	1-2	
Erythrocytes	0-2 /hpf	0 - 2
Squamous Epithelial Cell	few /hpf	
Crystal	NIL	
Cast	NIL	
Bacteria	NIL	
Others	NIL	
STOOL ANALYSIS		
MOTION		
Physical		
Colour	Brownish	
Consistency	Semi Formed	
Microscopic		
Pus Cells	1-3 /hpf	

Hajer Muhammad Hussin
Technician
MOH License No 9245





SID NO. : 01033925
Patient ID : 24013736
Name : Mr. IMRAN KHAN
Age / Gender : 33 Y / Male
Referrer : TRUCK OMAN
Consultant : Dr.Barea Al Hakim



Page : 4 of 5

Collection Date & Time : 22/08/2024 09:13:46
Received Date & Time : 22/08/2024 09:54:42
Reported Date & Time : 22/08/2024 11:04:48

National ID : 106704813

Nationality

: PAKISTAN

Partial Test Report

Test Name (Method/Specimen)	Result	Biological Reference
RBC Cells	1-2 /hpf	
E-HISTOLYTICA	NIL	
E-COLI	NIL	
Giardia Lamblia	NIL	
Taenia Saginata	NIL	
Taenia Solium	NIL	
Schistosoma Haematobium	NIL	
Ascaris Lumbricoides	NIL	
Trichis Trichiura	NIL	
Ancylostoma Duodenale	NIL	
Others	FAT GLOBULES (+) & UNDIGESTIVE (+)	
HAEMATOLOGY		
SCHLUMBERGER FITNESS TO WORK EDTA/Serum		
Complete blood count (CBC)		
Haemoglobin	13.9 gm/dl	13 - 18
TOTAL LEUCOCYTES COUNT	8390 Cells / Cumm	4000 - 11000
DIFFERENTIAL COUNT EDTA		
Neutrophil	44 %	45 - 70
Lymphocytes	43 %	15 - 45
Eosinophils	6 %	1 - 6
Monocyte	6 %	2 - 8
Besophils	0.1 %	less than 1


Hajer Muhammad Hussin
Technician
MOH License No 9245





SID NO. : 01033929
Patient ID : 24013736
Name : Mr. IMRAN KHAN
Age / Gender : 33 Y / Male
Referrer : TRUCK OMAN
Consultant : Dr.Barea Al Hakim



Page : 5 of 5

Collection Date & Time : 22/08/2024 09:13:46
Received Date & Time : 22/08/2024 09:54:42
Reported Date & Time : 22/08/2024 11:04:48

National ID : 106704813

Nationality : PAKISTAN

Partial Test Report

Test Name (Method/Specimen)	Result	Biological Reference
PACKED CELL VOLUME (HCT)	43.80 %	less than 54
RBC COUNT	5.48 millions/mm	4.5 - 5.5
MCV	79.9 fl	81.8 - 95.5
MCH	25.3 pg	27 - 32.3
MCHC	31.7 g/dL	32.4 - 35
PLATELET COUNT	267000 cu.mm	150,000 - 450,000
RDW-CV	15 %	11 - 16
RDW-SD	43 fl	35 - 56


Hajer Muhammad Hussin
Technician
MOH License No 9245



Patient Id :
Name : Mr. IMRAN KHAN
Consultant : Dr. Bassel Ali Al ratel

Age / Gender : 33/ m
Report Date : 24/08/2024

CHEST X-RAY - AP VIEW

- ❖ Both lung fields are clear without opacities or masses .
- ❖ Both hila are normal in size and density
- ❖ Normal cardio pericardial silhouette. Bones in view are unremarkable

Impression

Normal CXR

Dr. Bassel Ali Al ratel





Patient ID: 24013736
Name: IMRAN KHAN

Date: 24/08/2024
Age/Sex: 33/M

Abdominal Ultrasound

Indication:
No complaints

Technique:
Multiple sonographic images of the abdomen were assessed for grayscale appearance and color Doppler flow.

Findings:
The pancreas is not well visualized due to overlying bowel gas).

The liver is hyper-echoic, homogenous and does not contain masses, and demonstrates no evidence of dilated intrahepatic ducts. No focal lesions noted

The gallbladder is normal in size and position without stones. The common hepatic duct measures 3 mm in diameter (< 6mm is normal).
The hepatic and portal veins demonstrate normal directional flow.

The left kidney is normal in size, located in the pelvis and structure.
The right kidney is normal in size, location, and texture, cortical echotexture is normal, and no focal lesions are noted
The urinary bladder is full of Urine, normal size without masses the
The prostate is normal in size without calcification

The spleen is normal in appearance. Measures 11x6x5 cm
The colon is not distended
The inferior vena cava measures 15 mm in diameter (). The aorta measures 20 mm in diameter ().

Impression:
Increased liver parenchymal echogenicity
LEFT kidney is located in the pelvis but looks normal in structure .
Dr. Bassel Ali Al Ratel
24/08/2024

