

A handwritten signature in blue ink, appearing to be "N. S.", written over a horizontal line.

FOR COMPLETION BY EXAMINING DOCTOR OR NURSE
Further details of medical history and recreational activities

N = Normal A = Abnormal (please describe)		PHYSICAL EXAMINATION	
N	A		
/		1. Eyes & Pupils	Normal
/		2. E.N.T.	h
/		3. Teeth & Mouth	h
/		4. Lungs & Chest	h
/		5. Cardiovascular System	h
/		6. Abdo. Viscera	h
/		7. Hernial Orifices	h
/		8. Anus & Rectum	h
/		9. Genito-urinary	h
/		10. Extremities	h
/		11. Musculo-skeletal	h
/		12. Skin & Varicose Vns.	h
		13. C.N.S.	h

HEIGHT cm	WEIGHT kg	BMI	B.P.	PULSE /mins.	HEARING L R	VISION DISTANT NEAR Uncorrected Corrected	Colour Vision	Blood Group
183	101	30.2	130 90	76		R L R L 6/6 6/6 6/6 6/6	N	

N	A	LABORATORY AND OTHER SPECIAL INVESTIGATIONS		N	A
		1. Urinalysis			7. Audiogram
		2. Hb, Bloodcount, ESR			8. Lung Function
		3. LFT, RFT, RBS			9. Chest X-Ray
		4. Drug Screen			10. ECG
		5. Lipids (40 years +)			11. CVS risk for 40 yrs. & above
		6. Sickle Cell test			12. HIV, Hepatitis screening

OTHER FINDINGS (Physique, scars, disabilities, mental stability including behaviour, etc.)

HLP - Adv. Physician consultation - done
Advised diet & exercise - Started on treatment

ASSESSMENT:

☒ ALL AREAS ☐ FIT ☐ WITH RESTRICTION ☐ TEMPORARY UNFIT ☐ UNFIT

Date: Name (Block Capitals): Dr. / Nurse Signature:

REVIEW/CONSULTATION

Date: Name (Block Capitals): Dr. / Nurse Signature:

Dr. REHMAT MANSOOR SOLANKI
MEDICAL OFFICER
MOH Licence No.: 14330
APOLLO HOSPITAL MUSCAT



Id: 354751

05/10/2021 12:28:07

Bashir, Nauman

Male --- (---) Caucasian

Height: 173 cm Weight: 112 kg BP: 0/0 mmHg

HR: 75 bpm

PR: 154 ms

QRS: 98 ms

QT/QTcH: 364/390 ms

QTcB: 407 ms

QTcF: 392 ms

Rv5/v6: 1.87/1.73 mV

Sek-Lyon: 3.60 mV

Axis: 50/36/15 °

Med.:

Tech:

Note:



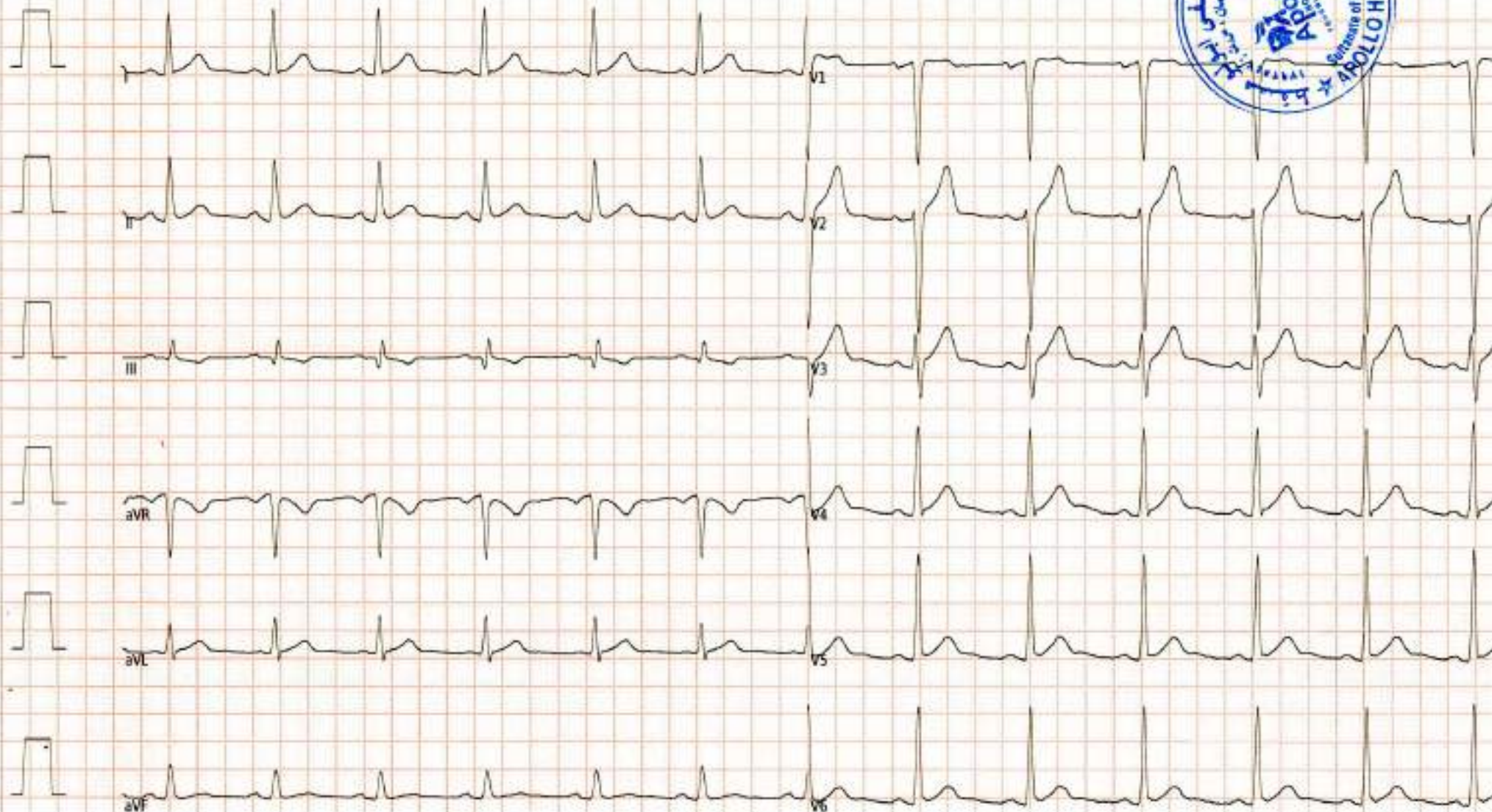

AUDIOGRAM EXAMINATION SHEET

FILE NO: 354751 BILL NO: DATE: 5/10/21

NAME: Neuman Bashir AGE / SEX: 39/M

COMPANY: Tsuck Oman DOB:

CONSULTANT (REF):



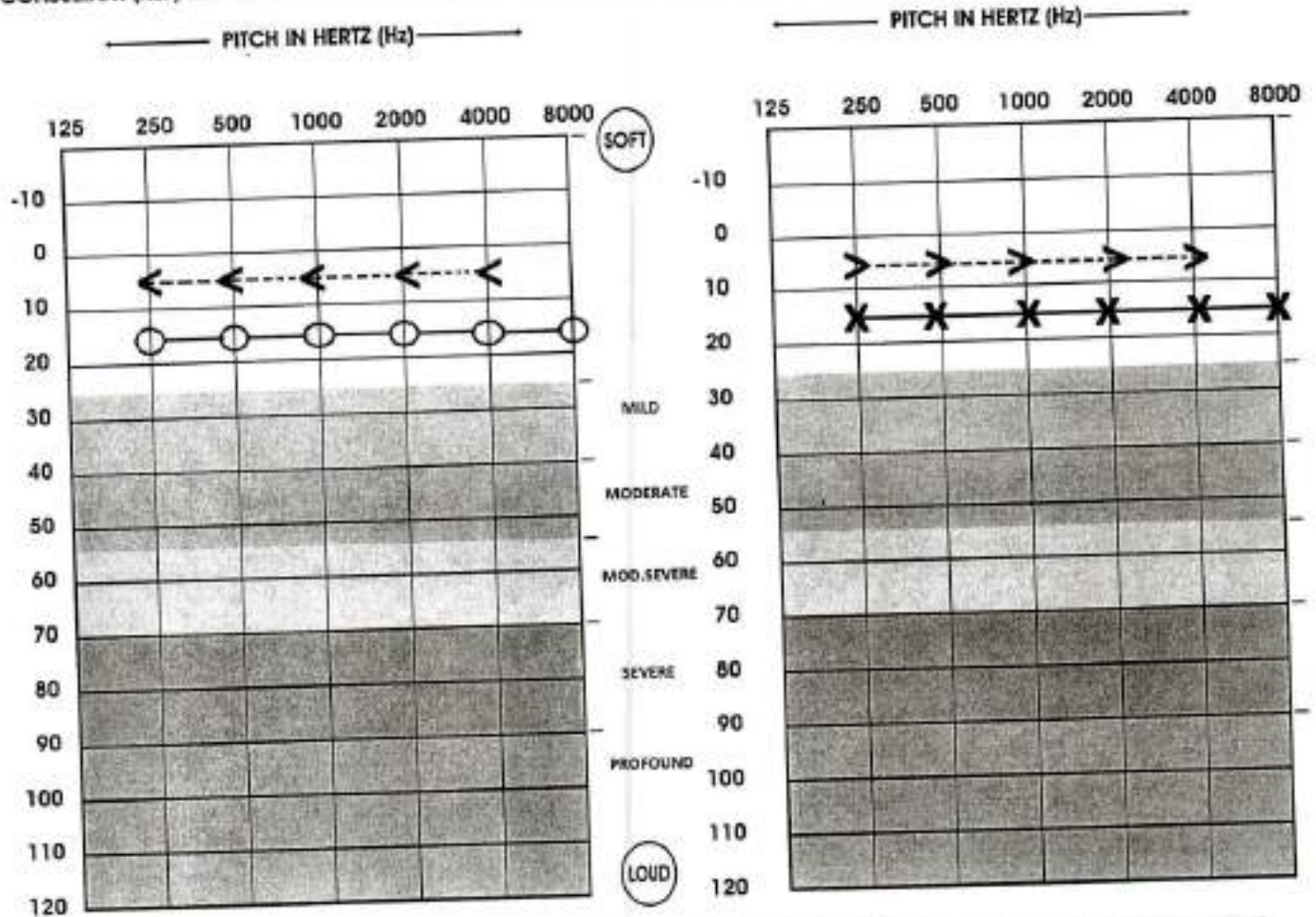

WEBER				

SPECIAL TESTS									
dBHL	PTA	SRT	SIS(%)	MCL	UCL	SISI	TDT	MLL/BBB	OAE
RIGHT	15								
LEFT	15								

INTERPRETATION :

BILATERAL HEARING SENSITIVITY WITHIN NORMAL LIMITS

RECOMMENDATION :

SIKKU SOMAN
AUDIOLOGIST
MOH Licence No. 16998
Apollo Hospital Muscat
AUDIOLOGIST

DEPARTMENT OF LABORATORY SERVICES

File No: 0354751
Name: NAUMAN BASHIR
Address:
Gender: M **Age:** 39 Y **Nationality:** PAKISTANI
GSM No.: 94708656 **ID Card No.:** 1000790755
Doctor: DR. SIMRAN IBRAHIM ANSARI

Report No: 0482077
Sample Date: 05/10/2021 **Time:** 11:13
Received Date: 05/10/2021 **Time:** 11:13
Report Date: 05/10/2021 **Time:** 12:23
Bill No: 1016467 **Bill Date:** 05/10/2021
Company: TRUCK OMAN LLC

INVESTIGATION	RESULT	REFERENCE RANGE
TRUCK OMAN PRE-EMPLOYMENT CHECK UP		
Fasting Blood Glucose	87.50 mg/dL	ADA Guidelines Normal <100 mg/dl Pre Diabetes 100-125 mg/dl Diabetes >126 mg/dl
ESR	04 mm/hr	Male : 0-10 mm/hour Female: 0-20 mm/hour
S.Creatinine	0.77 mg/dL	Male : 0.7 - 1.2 mg/dl Female : 0.5 - 0.9 mg/dl
Sickle cells (Screen)	Negative	
CBC		
WBC COUNT	9.40 $10^3/\mu\text{L}$	4.0-11.0 $\times 10^3/\text{mm}^3$
RBC	6.30 $10^6/\mu\text{L}$	4.20 - 6.30 $10^6/\mu\text{L}$
HGB	17.40 g/dl	male 13.5 - 18.0 g/dl female 11.5 - 16.0 g/dl
HCT	51.70 %	37.0 - 51.0 %
MCV	82.10 fL	80.0 - 97.0 fL
MCH	27.60 pg	26.0 - 32.0 pg
MCHC	33.70 g/dL	31.0 - 36.0 g/dL
RDW	14.10 %	11.0 - 14.5 %
NEUT#	4.70 $10^3/\mu\text{L}$	1.50 - 7.00 $10^3/\mu\text{L}$
LYMPH#	3.65 $10^3/\mu\text{L}$	0.60 - 4.10 $10^3/\mu\text{L}$
MONO#	0.81 $10^3/\mu\text{L}$	0.00 - 0.70 $10^3/\mu\text{L}$
EOS#	0.17 $10^3/\mu\text{L}$	0.00 - 0.40 $10^3/\mu\text{L}$
BASO#	0.07 $10^3/\mu\text{L}$	0.00 - 0.10 $10^3/\mu\text{L}$

Reported By:

Verified By:

Jothi Rigan

Dr. Mohammed Atif Syed

JOTHI

Lab Technologist

Dr. Mohammed Atif Syed
Specialist Pathologist

MOH License No:

Printed at: 05/10/2021 12:23:47

Page : 1 of 4

DEPARTMENT OF LABORATORY SERVICES

File No: 0354751	Report No: 0482077
Name: NAUMAN BASHIR	Sample Date: 05/10/2021 Time: 11:13
	Received Date: 05/10/2021 Time: 11:13
Address:	Report Date: 05/10/2021 Time: 12:23
Gender: M Age: 39 Y Nationality: PAKISTANI	Bill No: 1016467 Bill Date: 05/10/2021
GSM No.: 94708656 ID Card No.: 1000790755	Company: TRUCK OMAN LLC
Doctor: DR. SIMRAN IBRAHIM ANSARI	

INVESTIGATION	RESULT	REFERENCE RANGE
NEUT%	50.10 %	37.0 - 72.0 %
LYMPH%	38.80 %	10.0 - 58.5 %
MONO%	8.60 %	0.0 - 14.0 %
EOS%	1.80 %	0.0 - 6.0 %
BASO%	0.70 %	0.0 - 1.0 %
PLATELET	215.00 $10^3/uL$	140 - 440 $10^3/uL$
LFT		
Total Bilirubin	0.51 mg/dL	Up to 1.1 mg/dL
Direct Bilirubin	0.09 mg/dL	Up to 0.3 mg/dL
Indirect Bilirubin	0.42 mg/dL	0.2 - 0.8 mg/dL
AST (SGOT)	26.00 U/L	Men : 10 - 50 U/L
		Female : 10 - 35 U/L
ALT (SGPT)	42.90 U/L	Men : Up to 41 U/L
		Female : 10 - 35 U/L
ALP	51.60 U/L	Men : 40 - 129 U/L
		Female : 35 - 104 U/L
Total Protein	7.80 g/dL	6.6 - 8.7 g/dL
Albumin	4.80 g/dL	3.4 - 4.8 g/dL
Globulin	3 g/dL	1.8 - 3.6 g/dL
GGT	24.30 U/L	0 - 50 U/L
A:G Ratio	1.6	1.1-1.8
LIPID PROFILE		
Total Cholesterol	235.20 mg/dL	< 200 mg/dL
Triglyceride	391.90 mg/dL	<150 mg/dl

Reported By:

Verified By:

Jothi Rajan

Dr. Mohammed Atif Syed

JOTHI
Lab Technologist

Dr. Mohammed Atif Syed
Specialist Pathologist

MOH License No:

Printed at: 05/10/2021 12:23:47

Page : 2 of 4

DEPARTMENT OF LABORATORY SERVICES

File No: 0354751
Name: NAUMAN BASHIR
Address:
Gender: M **Age:** 39 Y **Nationality:** PAKISTANI
GSM No.: 94708656 **ID Card No.:** 1000790755
Doctor: DR. SIMRAN IBRAHIM ANSARI

Report No: 0482077
Sample Date: 05/10/2021 **Time:** 11:13
Received Date: 05/10/2021 **Time:** 11:13
Report Date: 05/10/2021 **Time:** 12:23
Bill No: 1016467 **Bill Date:** 05/10/2021
Company: TRUCK OMAN LLC

INVESTIGATION	RESULT	REFERENCE RANGE
HDL - CHOL	51.80 mg/dl	>45 mg/dl
LDL - CHOL	105.02 mg/dl	<100 mg/dl
Total Chol/HDL Chol ratio	4.54	Desirable < 4
URINE DRUG SCREEN		
Amphetamine (AMP)	Negative	Negative
Barbiturates (BAR)	Negative	Negative
Cocaine (COC)	Negative	Negative
Morphine (MOR)	Negative	Negative
Marijuana (THC)	Negative	Negative
URINE ROUTINE ANALYSIS		
PHYSICAL		
Quantity	20 ml	
Colour	Pale yellow	
Sp. Gravity	1.025	
pH	Acidic	
Appearance	Clear	
CHEMICAL		
Glucose	Trace	
Protein	Trace	
Ketones	Negative	
Blood	Negative	
Bilirubin	Negative	
Urobilinogen	Normal	
Nitrite	Negative	

Reported By:

Jothi Rujar

JOTHI

Lab Technologist

MOH License No:

Printed at: 05/10/2021 12:23:47

Verified By:

Dr. Mohammed Atif Syed

Dr. Mohammed Atif Syed
Specialist Pathologist

DEPARTMENT OF LABORATORY SERVICES

File No: 0354751	Report No: 0482077
Name: NAUMAN BASHIR	Sample Date: 05/10/2021 Time: 11:13
	Received Date: 05/10/2021 Time: 11:13
Address:	Report Date: 05/10/2021 Time: 12:23
Gender: M Age: 39 Y Nationality: PAKISTANI	Bill No: 1016467 Bill Date: 05/10/2021
GSM No.: 94708656 ID Card No.: 1000790755	Company: TRUCK OMAN LLC
Doctor: DR. SIMRAN IBRAHIM ANSARI	

INVESTIGATION	RESULT	REFERENCE RANGE
---------------	--------	-----------------

MICROSCOPIC

Pus Cell	1-2 Cells/hpf
RBC	NIL
Epithelial Cells	Few cells/hpf
Casts	NIL
Crystals	NIL
Others	NIL

STOOL ROUTINE ANALYSIS

PHYSICAL

Colour	Brownish
Consistency	Semisolid
Reaction	Alkaline

MICROSCOPIC

Ova:	NIL
Cyst:	NIL
Pus Cells:	1-2 Cells/hpf
RBCs	Nil Cells/hpf
Others	Nil

Reported By:

Jothi Rajan

JOTHI

Lab Technologist

MOH License No:

Printed at: 05/10/2021 12:23:47

Verified By:

Dr. Mohammed Atif Syed

Dr. Mohammed Atif Syed
Specialist Pathologist

NAME	: NAUMAN BASHIR	AGE	: 39 Y (02/12/1981)
GENDER	: Male	PATIENT ID	: 354751
COMPANY	: TRUCK OMAN LLC (Credit)	DATE	: 05/10/2021 18:27 PM
CONSULTANT	: DR. SIMRAN IBRAHIM ANSARI	BILL NO	: 1016467
BILL DATE	: 05/10/2021		
TEST NAME	: CHEST PA		

X-RAY CHEST PA VIEW

Bilateral lung fields are clear. No mass lesion or opacification.

Trachea is mid line.

Bilateral hilar shadows are symmetrical and normal in size .

Cardiac silhouette is normal. No signs suggestive of cardiac enlargement .

Bony thoracic cage appears normal.

No Soft tissue mass or calcification can be seen

Bilateral costophrenic angles are clear.

IMPRESSION:

Normal radiograph of the chest.

Please correlate clinically & other investigation.

Please note: This is a imaging study and has its own limitations. This is a opinion based on image interpretation and it is not a diagnosis on itself. Impression should be considered as professional opinion & correlated with clinical evidence. Reconfirmed by further investigations and relevant data as indicated. If possible the findings should be reconfirmed on higher resolution imaging, special sections and sequences and with other modalities.

DR. WASSAN A KHUDHAIR AL SAEDI

Dr. WASSAN ABDEL REHMAN
RADIOLOGIST - RADIOLOGIST
DGR License No. : 14683
Apollo Hospital Muscat