

MEDICAL FITNESS CERTIFICATE

FILE: 197009 DATE: 07.09.2019
NAME : MAZHAR IQBAL RIAZ MUHAMMAD
CIVIL NO :85710837 NATIONALITY: PAKISTANI
AGE/DOB:10/10/1980
SEX:MALE HEIGHT: 172 cms WEIGHT: 78 kgs



VISION: RE:6/6 LL: 6/6 BP: 140/90mm of Hg
HEART: Normal PULSE: 76/min
LUNGS: Normal CNS: Normal
ABDOMEN: Normal ENT: Normal
SKIN: Normal HERNIA: Nil

INVESTIGATIONS:

COMPLETE BLOOD COUNT: Normal	SGOT,SGPT: Normal
RBS TEST :Normal	UREA, CREATININE: Normal
VDRL/TPHA: Non-Reactive	URINE ROUTINE: Normal
HIV I&II(ELISA) : Negative	X RAY : Normal
Anti HCV(ELISA): Negative	E.C.G : Normal
HBsAg(ELISA) : Negative	

CONCLUSION : Medically Fit.

Signature:



Oman Al Khair Hospital LLC

P.O. Box 400, P.C. : 511, Ibri, Sultanate of Oman
Tel: +968 2568 8075, Fax: +968 2568 8025
Email : oakh.ibri@asterhospital.com
www.asterhospital.com
A Unit of DM Healthcare LLC

مستشفى عمان الخير م.م.ش

ص.ب ٤٠٠ الرمز البريدي ٥١١، عبرى، سلطنة عمان
هاتف: +٩٦٨ ٢٥٦٨٨٠٧٥ فاكس: +٩٦٨ ٢٥٦٨٨٠٢٥
البريد الإلكتروني: oakh.ibri@asterhospital.com
www.asterhospital.com
وحدة من مجموعة د.عبدالله بن محمد الصبيح

DEPARTMENT OF LABORATORY MEDICINE

File No: 0197009
Name: MAZHAR IQBAL RIAZ MUHAMMAD
Address:
Gender: M Age: 38 Y Nationality: PAKISTANI
GSM No.: 99935723 ID Card No.: 85710837
Ref. By: EXTERNAL DOCTOR

Report No: 0505980
Sample Date: 07/09/2019 Time: 11:52
Received By: ASHWINI
Received Date: 07/09/2019 Time: 11:58
Report Date: 07/09/2019 Time: 13:01
Bill No: 0680023 Bill Date: 07/09/2019
Report Status: Final

INVESTIGATION	RESULT	REFERENCE RANGE
MEDICAL CHECK UP		
RBS (RANDOM BLOOD SUGAR)	6.82 mmol/L	3.9 - 7.8
Method - Hexokinase	122.76 mg/dL	70 - 140
CREATININE - SERUM	80.83 mmol/L	44.2 - 123.7
Method - Jaffe Method	0.91 mg/dl	0.5 - 1.4
UREA - SERUM	4.6 mmol/L	1.7 - 8.3
Method - Kinetic Assay	27.63 mg/dL	10.2 - 49.8
SGOT (AST)-SERUM (IFCC)	30.4 U/L	Male: up to 40.0 Female: up to 32.0
SGPT (ALT)-SERUM (IFCC)	69.3 U/L	Male: 10-50 Female: 10-35
HB (HEMOGLOBIN)	16.5 gm/dl	Male: 13 - 18 gm/dl Female: 11 - 15 gm/dl
TOTAL WBC COUNT	10930 cells/cumm	4000 - 11000 cells/cumm
TOTAL RBC COUNT	5.5 million/cu	MALE: 4.5-6.5 million/cu FEMALE: 3.9-5.5 million/cu
PCV (PACKED CELL VOLUME)	47.1 %	Males: 42% - 52% Females: 37% - 47%
MCV (MEAN CORPUSCULAR VOLUME)	85.6 FL	76 - 96 FL
MCH (MEAN CORPUSCULAR HEMOGLOBIN)	30.0 PG	27 - 33 PG
MCHC (MEAN CORPUSCULAR HEMOGLOBIN CONCENTRATION)	35.0 g/dl	32 - 36 g/dl
PLATELET COUNT	2.47 lakhs/cumm	1.0 - 4.0 lakhs/cumm
DC (DIFFERENTIAL COUNT)		
NEUTROPHILS	62.2 %	40-75%
LYMPHOCYTES	29.9 %	20-45%
EOSINOPHILS	1.2 %	2-6 %

Processed By
ASHWINI
Lab Technologist

Released By
ASHWINI
Lab Technologist

Specialist Pathologist

Printed At: 07/09/2019 14:00 PM

Page 1 of 2

Oman Al Khair Hospital LLC

P.O. Box 400, P.C. : 511, Ibri, Sultanate of Oman
Tel: + 968 2568 8075, Fax: +968 2568 8025
Email: oakh.ibri@asterhospital.com
www.asterhospital.com
A Unit of DM Healthcare LLC

مستشفى عمان الخير م.م.ش

البريد : ٤٠٠ الرمز البريدي : ٥١١ - عبرى - سلطنة عمان
هاتف : +٩٦٨ ٢٥٦٨ ٨٠٧٥ - فاكس : +٩٦٨ ٢٥٦٨ ٨٠٢٥
البريد الإلكتروني : oakh.ibri@asterhospital.com
www.asterhospital.com
وحدة من مجموعة ديمير للرعاية الصحية

DEPARTMENT OF LABORATORY MEDICINE

File No: 0197009
Name: MAZHAR IQBAL RIAZ MUHAMMAD
Address:
Gender: M Age: 38 Y Nationality: PAKISTANI
GSM No.: 96935723 ID Card No.: 85710837
Ref. By: EXTERNAL DOCTOR

Report No: 0505986
Sample Date: 07/09/2019 Time: 11:52
Received By: ASHWINI
Received Date: 07/09/2019 Time: 11:58
Report Date: 07/09/2019 Time: 13:01
Bill No: 0680223 Bill Date: 07/09/2019
Report Status: Final

INVESTIGATION	RESULT	REFERENCE RANGE
MONOCYTES	6.4 %	2-8 %
BASOPHILS	0.3 %	0-1 %
HIV 1&2 (ANTIGEN - ANTIBODY)	Non Reactive (0.255)	Non Reactive: less than 1.000 Reactive: equal or more than 1.000
HEPATITIS B SURFACE ANTIGEN (HBsAg)	Non Reactive (0.503)	Non Reactive: less than 1.000 Reactive: equal or more than 1.000
HEPATITIS C VIRUS ANTIBODY	Non Reactive (0.074)	Non Reactive: less than 1.000 Reactive: equal or more than 1.000
VDRL (Rapid Chromatography)	NON - REACTIVE	
URINE ROUTINE		
URINE BIOCHEMISTRY		
GLUCOSE	NIL	
PROTEIN	NIL	
KETONE	NIL	
BILIRUBIN	NIL	
pH	ACIDIC	
UROBILINOGEN	NORMAL	
URINE MICROSCOPY (Centrifugation Method)		
RED BLOOD CELLS (RBC)	NIL /hpf	
PUS CELLS	0 - 2 /hpf	
EPITHELIAL CELLS	NIL /hpf	
CRYSTALS	NIL /hpf	
CAST	NIL /hpf	
BACTERIA	Present /hpf	
YEAST CELLS	NIL /hpf	

Processed By
ASHWINI
Lab. Technologist

Released By
ASHWINI
Lab. Technologist

Specialist Pathologist

Printed at: 37/09/2019

Oman Al Khair Hospital LLC

P.O. Box 400, P.C.: 511, Ibri, Sultanate of Oman

Tel: +968 2568 8075, Fax: +968 2568 8025

Email: oakh.ibri@asterhospital.com

www.asterhospital.com

A Unit of DM Healthcare LLC

مستشفى عمان الخير م.م.ش

مبنى: 1، البريد المرفق 400، إيري، سلطنة عمان

هاتف: +968 2568 8075، فاكس: +968 2568 8025

البريد الإلكتروني: oakh.ibri@asterhospital.com

www.asterhospital.com

وحدة من مجموعة ديمير للرعاية الصحية

19/009

MAZHAR IQBA RIAZ

9/1/2019 12:16:23 PM

Oman AlKhair Hospital

ECG

Rate 91

PR 126

QRS 111

QT 369

QTc 455

--AXIS--

P 42

QRS 8

T 29

12 Lead; Standard Placement



Signature: *[Handwritten Signature]*



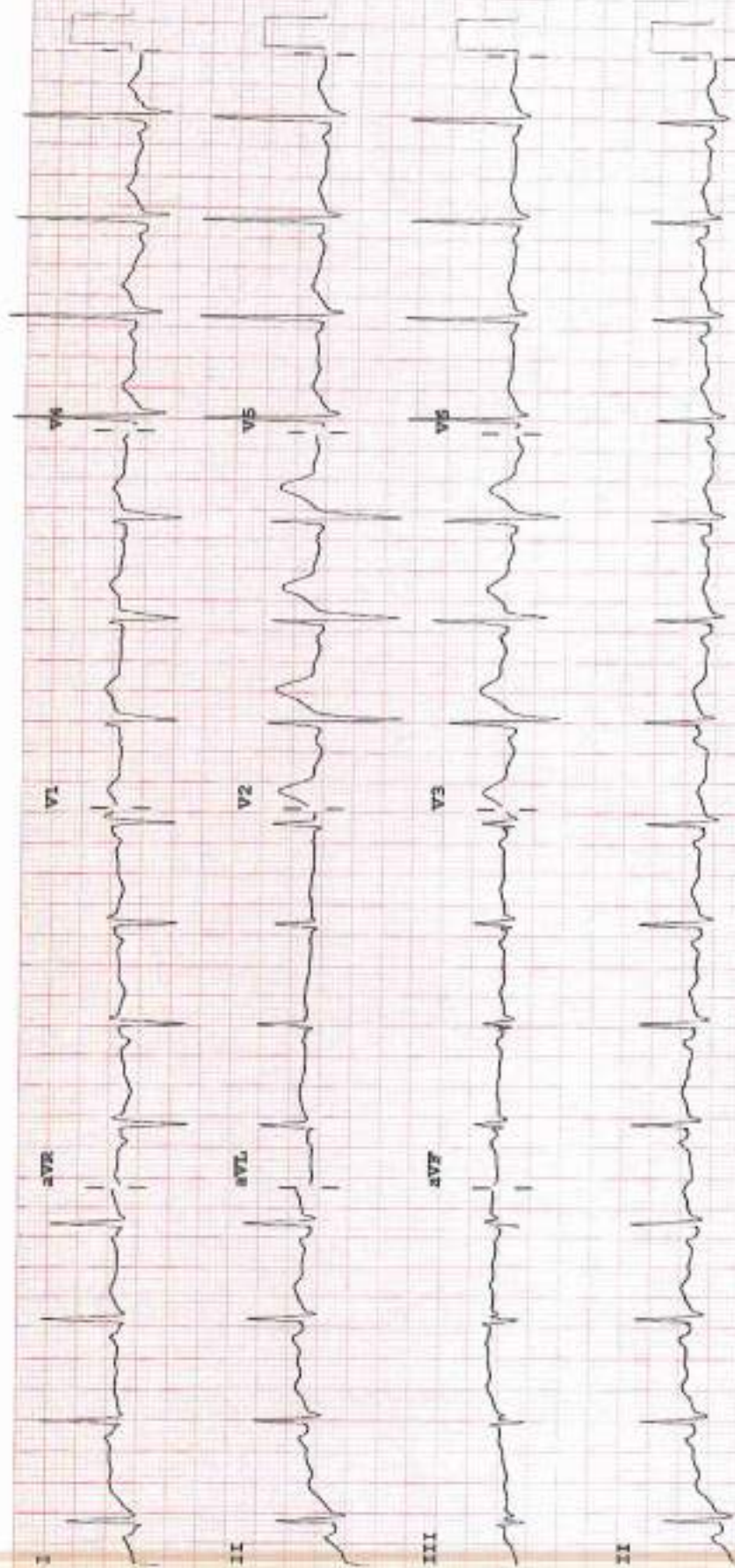

Device:

Speed: 25 mm/sec Limb: 10 mm/mV Chest: 10.0 mm/mV

50~ 0.50~ 40 Hz W

P10

L

P?

X-RAY REPORT

Doc No:	0054774
Name:	MAZHAR IQBAL RIAZ MUHAMMAD
Age/DOB:	38 Y ID Card No 85710837
Sex:	Male
Referred By:	EXTERNAL DOCTOR
Clinical Diagnosis:	
X-Ray/UltraSound	CHEST X-RAY
Date:	07/09/2019
X-Ray Film No:	TRUCK OMAN
Bill No:	0680223
Charge Sheet No:	

Both lung fields are normal

Both cp angles are clear

Mediastinal shadow and bony thorax are normal

Cardiac configuration is within normal limits

Conclusion: A normal X-ray appearance

Signature:



د. أكشاي شانوواس
DR. AKSHAY SHANUWAS
رئيس الأشعة
LICENCE NO: 12874
أخصائي أشعة
RADIATION PHYSICIST

Seal



Oman Al Khair Hospital LLC

P.O. Box 400, P.C. : 511, Ibri, Sultanate of Oman
Tel: + 968 2568 8075, Fax: +968 2568 8025
Email: oakh.ibri@asterhospital.com
www.asterhospital.com
A Unit of DM Healthcare LLC

مستشفى عمان الخير م.م.ش

م.م.ش عمان الخير البريدي 411، ص.ب. 400، سلطنة عمان
هاتف: +968 2568 8075، فاكس: +968 2568 8025
البريد الإلكتروني: oakh.ibri@asterhospital.com
www.asterhospital.com
وحدة من مجموعة د.مورين للرعاية الصحية